0 Ð \bigcirc Ð 0

PELUIPERINEOLOGY

A multidisciplinary pelvic floor journal

INSTRUCTIONS FOR AUTHORS

The manuscripts including tables and illustrations must be submitted to Pelviperineology only via the Isubmit system **www.isubmit.it**. This enables a rapid and effective peer review. Full upload instructions and support are available online from the submission site.

In <u>http://www.pelviperineology.org/pelviperineology authors in-</u> <u>structions. html</u> please find the updated guidelines for the Authors.

Contents

- 38 On seeking PubMed status for the journal Pelviperineology (PPj) THE EDITORS
- 39 Opinions and evidence on management of pelvic organ prolapse. Review and consensus statement (POP Working Group)

F. LA TORRE, F. PUCCIANI, G. DODI, G. GIULIANI, A. FRASSON, D. COLETTA AND P. PETROS

- Post vesico-vaginal fistula repair incontinence A new hypothesis and classification potentially guide prevention and cure
 P. PETROS, G. WILLIAMS, A. BROWNING
- 51 The spectrum of anorectal malformations: a congenital disease for the general surgeons P. MIDRIO
- 52 Vaginal evisceration in a patient with post hysterectomy vault prolapse managed conservatively with a vaginal ring pessary A. CHRYSOSTOMOU
- 53 MR imaging of vaginal morphology, paravaginal attachments and ligaments. Normal features V. PILONI
- 60 Chronic pelvic pain syndrome in women. Review and preliminary results with low-energy extracorporeal shock wave therapy
 - A. MENEGHINI, M. TREVISAN, E. LAMPROPOULOU, N. MENEGHINI
- 67 Letters to the Editor
 Re Native surgery and pelvic floor surgery, P. Petros
 Correspondence on the cardinal ligament, R. De Caro, M. NEUMAN

ALL STREET









'Taxe Perçue' 'Tassa Riscossa' - Padova C.M.P. Poste Italiane s.p.a. Spedizione in Abb. Post. - 70% - DCB Padova

A.M.I. TOA / TVA System for Female Stress Urinary Incontinence

Q.: Who needs an adjustable sling?

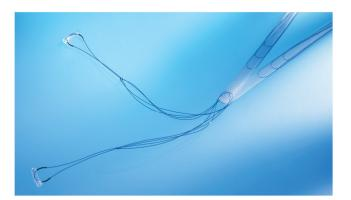

If you think adjustability for slings is just a marketing ploy, it might be time to reconsider. The data below is taken from an analysis of **six**, **peer-reviewed studies** published, comprising a total of **392 patients** treated with either the A.M.I. TVA or TOA System for female stress urinary incontinence. The results speak for themselves.

A.: About 30% of patients.

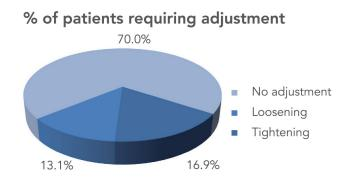

High success rate

- 90.3% completely dry
- 6.4% considerably/substantially improved



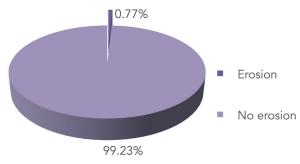



Advantages of Adjustment

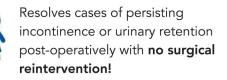

Effective treatment for **high-risk groups** (e.g. combined SUI and voiding dysfunction), **severe SUI**, or patients with **previous failed treatment**.



Vol. 34

N. 2 June 2015

PELVIPERINEOLOGY

A multidisciplinary pelvic floor journal

www.pelviperineology.org

Editors

GIUSEPPE DODI, Colorectal Surgeon, Italy - Andri Nieuwoudt, Gynaecologist, Nederland Peter Petros, Gynaecologist, Australia - Akin Sivaslioglu, Urogynecologist, Turkey Florian Wagenlehner, Urologist, Germany

Editorial Board

BURGHARD ABENDSTEIN, Gynaecologist, Austria ROBERTO ANGIOLI, Gynaecologist, Italy JACQUES BECO, Gynaecologist, Belgium CORNEL PETRE BRATILA, Gynaecologist, Romania SHUQING DING, Colorectal Surgeon, P.R. China PIERRE GADONNEIX, Urogynaecologist, France KLAUS GOESCHEN, Urogynaecologist, Germany DARREN M. GOLD, Colorectal Surgeon, Australia DANIELE GRASSI, Urologist, Italy ALDO INFANTINO, Colorectal Surgeon, Italy WOLFRAM JAEGER, Gynaecologist, Germany DIRK G. KIEBACK, Gynaecologist, Germany FILIPPO LA TORRE, Colorectal Surgeon, Italy NUCELIO LEMOS, Gynaecologist, Brazil BERNHARD LIEDL, Urologist, Germany ANDRI MULLER - FUNOGEA, Gynaecologist, Germany MENAHEM NEUMAN, Urogynaecologist, Israel OSCAR CONTRERAS ORTIZ, Gynaecologist, Argentina PAULO PALMA, Urologist, Brazil FRANCESCO PESCE, Urologist, Italy MARC POSSOVER, Gynaecologist, Switzerland FILIPPO PUCCIANI, Colorectal Surgeon, Italy RICHARD REID, Gynaecologist, Australia GIULIO SANTORO, Colorectal Surgeon, Italy YUKI SEKIGUCHI, Urologist, Japan SALVATORE SIRACUSANO, Urologist, Italy MARCO SOLIGO, Gynaecologist, Italy JEAN PIERRE SPINOSA, Gynaecologist, Switzerland MICHAEL SWASH, Neurologist, UK VINCENT TSE, Urologist, Australia PETER VON THEOBALD, Gynaecologist, Reunion Island, France PAWEL WIECZOREK, Radiologist, Poland QINGKAI WU, Urogynecologist, P.R. China RUI ZHANG, Urogynaecologist, P.R. China CARL ZIMMERMAN, Gynaecologist, USA

Sections

Aesthetic gynecology - Red Alinsod (USA) Andrology - Andrea Garolla (Italy) Chronic pelvic pain - Marek Jantos (Australia) -Ezio Vicenti (Italy) Imaging - Vittorio Piloni (Italy) Medical Informatics - Maurizio Spella (Italy) Pediatric Surgery - Paola Midrio (Italy) Pelvic floor Rehabilitation - Donatella Giraudo (Italy), Gianfranco Lamberti (Italy) Psychology - Sibylla Verdi Hughes (Italy) Sacral Neurostimulation - Maria Angela Cerruto (Italy) Sexology - Oscar Horky (Australia) Statistics - Carlo Schievano, (Italy)

Official Journal of the: International Society for Pelviperineology (www.pelviperineology.com) Pelvic Reconstructive Surgery and Incontinence Association (Turkey) Perhimpunan Disfungsi Dasar Panggul Wanita Indonesia Romanian Uro-Gyn Society

Editorial Office: LUISA MARCATO e-mail: luisa.marcato@sanita.padova.it Quarterly journal of scientific information registered at the Tribunale di Padova, Italy n. 741 dated 23-10-1982 and 26-05-2004 Editorial Director: GIUSEPPE DODI Printer "Tipografia Veneta" Via E. Dalla Costa, 6 - 35129 Padova - e-mail: info@tipografiaveneta.it

On seeking PubMed status for the journal Pelviperineology (PPj)

THE EDITORS

A major claim for the PPJ's request for PubMed status is that our policy, which encourages innovation, has allowed publication of major discoveries in innovative papers often rejected by other pelvic floor journals, in particular, those concerning the Integral Theory System (ITS). Innovation emphasis we see as the only way to overcome a major weakness in the peer review system; comfort with the familiar and discomfort outside its narrow field of knowledge.

Many consider the ITS to be the next pelvic floor paradigm. In encouraging publication of the ITS scientific studies, PPj has, in some way, virtually morphed into the de facto 'Home Journal' of the ITS.

In 2007, the first editorial of Pelviperineology¹ described the historical origins of the English version of the journal. PPj evolved from AAVIS (Australasian Association of Vaginal and Incontinence Surgeons) founded in 1996. From its inception, AAVIS was a multidisciplinary pelvic floor society of gynaecologists, urologists and coloproctologists, providing a support group for these surgeons who were the first in the world to adopt the Integral Theory paradigm of Petros and Ulmsten. They were also the first surgeons as a group to perform the tension free suburethral intravaginal slingplasty (TVT/IVS) procedures which the Editorial described as "the beginning of a revolution in pelvic medicine. Advances in our understanding of anatomy and physiology and the development of surgical prostheses have provided new options for pelvic surgeons".

The editorial continued, "Pelviperineology will seek to explore the integrated pelvis and publish articles from the four corners of the world. We hope this journal can be free of politics and so rise above the self-interest of any particular group. We will try to achieve this by being open to diverse views and consider alternative solutions when we can find them. We hope you can join us on this journey".

PPj has been a haven for the 'diverse views' of the 2007 Editorial. It has been a veritable lifeline for publications associated with the Integral Theory (IT). Many original IT articles concerning conditions which grossly affect patients' quality of life were published for the first time in PPJ. Many of these ground breaking discoveries which include surgical cure of non-sphincteric fecal incontinence, obstructive defecation syndrome, chronic pelvic pain, obstructive micturition had been rejected by mainstream pelvic journals such as Neurourology and Urodynamics, Disease of Colon and Rectum, International Urogynecology Journal, European Journal of Urology and so on.

One can only hypothesize why. Perhaps it is because these pelvic floor journals place great store on the "Peer Review" system which falls down in works which involve a change in thinking. This process was explained by Thomas Kuhn² in his "Structure of Scientific revolutions", as follows: "Normal science, for example, often suppresses fundamental novelties because they are necessarily subversive of its basic commitments". And later³ "When the profession can no longer evade anomalies that subvert the existing tradition of scientific practice- then begin the extraordinary investigations that lead the profession to a new basis for the practice of science".

With regard to "the fundamental novelties being necessarily subversive of its basic commitments",² pelvic symptoms to date have been treated according to the Urodynamic paradigm, which states that other than urinary stress incontinence, most symptoms of pelvic pain, bladder & bowel dysfunction are considered as being incurable. However, this paradigm was invalidated in 2006 by the Cochrane Report.⁴ A large part of "the extraordinary investigations that lead the profession to a new basis for the practice of science" have been made possible only because of the mission statement expounded in the 2007 Editorial,¹ 'this by being open to diverse views and consider alternative solutions when we can find them'.

This continues to be so, as evidenced by the large number of articles validating the Integral Theory's predictions between 2007 to this day. In the process, as well as being open to 'diverse views' on pelvic floor, PPj has become the de facto 'home journal' for what many consider to be the next pelvic floor paradigm, the Integral Theory System.

REFERENCES

- 1. Editorial. Pelviperineology 2007; 26: 3.
- Kuhn T. The Structure of Scientific Revolutions, 3rd Ed University of Chicago Press, 1996, p 5.
- Kuhn T. The Structure of Scientific Revolutions, 3rd Ed University of Chicago Press, 1996, p 6.
- Glazener CMA, Lapidan MC. Urodynamic investigations for the management of urinary incontinence in children and adults (Cochrane Review), *The Cochrane Library*, 2006; Issue 1.

Opinions and evidence on management of pelvic organ prolapse. Review and consensus statement (POP Working Group)

FILIPPO LA TORRE¹, FILIPPO PUCCIANI², GIUSEPPE DODI³, GIUSEPPE GIULIANI¹, ALVISE FRASSON³, DIEGO COLETTA¹ and PETER PETROS⁴

¹ Coordinator POP Working Group, Università La Sapienza di Roma

² Università di Firenze

³ Università di Padova

⁴ University of N.S.W., Sydney

Abstract: Pelvic organ prolapse is a global health concern affecting adult women of all ages. POP can be defined as a downward descent of female pelvic organs, including the bladder, uterus, post-hysterectomy vaginal cuff and the small or large bowel, resulting in protrusion of the vagina, uterus, or both. Its development is multifactorial, with vaginal childbirth, advancing age, and increasing body-mass index as the most consistent risk factors. Vaginal delivery, hysterectomy, chronic straining, normal ageing, and abnormalities of connective tissue or connective-tissue repair predispose some women to disruption, stretching, or dysfunction of the levator ani complex, connective-tissue attachments of the vagina, or both, resulting in prolapse. Patients generally present with several complaints, including bladder, bowel, and pelvic symptoms. No guidelines exist regarding the management and treatment of these disorders. This paper is a reduced version of the original Consensus Statement of an Italian POP Working Group whose intention was to give guidance and support for the approaches to problems of the pelvic floor, to suggest recognized guidelines and to stimulate further studies of the topic. *Contents:* 1) Male/female pelvic anatomy; 2) Pelvic Organ Prolapse (POP): Literature update; 3) The Integral Theory; 4) POP and faecal incontinence; 5) POP and obstructed defecation; 6) How to evaluate POP; 7) The role of imaging; 8) The minimum/correct work-up for POP evaluation; 9) The urogynecological view; 10) The role of conservative treatment; 11) The surgeon role in front of POP; 12) Sacrocoloppexy and rectopexy; 13) The pexies are the gold ation and management.

Keywords: Pelvic organ prolapse; Incontinence; Obstructed defecation; Mesh, Integral Theory; TFS.

1. MALE/FEMALE PELVIC ANATOMY (Updates & limits of our knowledge)

The Pelvic Floor is composed of organs, muscle, fascia and ligaments, interconnected with each other and the bony pelvis by an extensive fibro-elastic network containing virtual anatomical spaces.¹ The pelvic floor is composed of levator ani, coccygeus muscles with their fascia, perineal membrane, superficial perineal muscles, deep perineal muscles and perineal body.

Three kinds of fascia can be described: visceral, parietal and endo-pelvic which is attached to the tendinous arcs at the pelvic side wall. The levator ani muscles ileococcygeous, pubo-rectalis and pubo-coccygeous (further divided in pubo-perinealis, pubo-vaginalis, and the pubo-analis) (Table 1)^{2.3} are composed mostly of type I striated muscle fibers. [*Level of Evidence [LE] 2A, Grade of Recommendation [GR] B*]. The perineal membrane is a triangularshaped fibro-muscular structure, attached to the pubic bones anteriorly.^{4.5} The deep and superficial transverse perinei have a supporting function, bulbo-spongiosus and ischio-cavernosus muscles sexual functions. The arcus tendineus levator ani and the arcus tendineus fascia pelvis attach muscles to the pelvic side wall.

Central and peripheral nervous systems regulate all functions.⁶ [*LE 1B, GR A*]. The peripheral nervous system supplies the pelvic floor with:

- branches of the sacral plexus: the pudendal nerve (coursing inferior to the pelvic floor)
- levator ani nerve (coursing superior to the pelvic floor)
- parasympathetic pelvic splanchnic nerves (nervi erigentes)
- hypogastric nerve (sympathetic).¹

2. PELVIC ORGAN PROLAPSE (POP): LITERATURE UPDATE (last 10 years)

Vaginal delivery poses the strongest risk factor for POP.⁷ Abnormalities of connective tissue predispose to pelvic organ prolapse (POP); excess straining is thought may cause pudendal nerve neuropathy,⁸ associated with POP.⁹

Increased MMP-1 immunohistochemical expression in utero-sacral ligaments is associated with urogenital prolapse.¹⁰ Elastin metabolism studies suggest increased degradation but also abnormal synthesis in woman with POP.¹¹

High-risk pedigrees and linkage analysis showed evidence for significant genome-wide linkage on several chromosomes.^{12,13}

3. THE INTEGRAL THEORY: A MUSCULO-ELASTIC THEORY OF PELVIC FLOOR FUNCTION AND DYS-FUNCTION

In according with Petros,^{14,15} POP and its symptoms such as urinary stress, urge, abnormal bowel, bladder emptying, some forms of pelvic pain and fecal incontinence are caused by laxity in the vagina or its supporting ligaments, a result of altered connective tissue. The main etiologies were childbirth related laxity compounded by ageing. The vagina is suspended like a suspension bridge, with the ligaments above and the muscles below (Fig. 1). The muscle forces (arrows) contract against the suspensory ligaments to give the bridge form and strength. Because the ligaments and vagina are the ultimate supports of the bladder and rectum (Fig. 1-2) anything which damages these structures can also affect the structure and function of bladder and rectum.

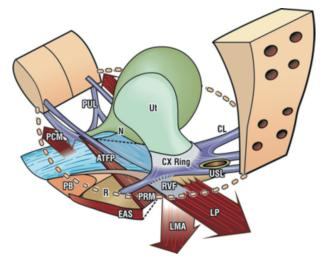

Figure 1. – Integral Theory. View of pelvis from above and behind. Arrows: muscle forces.

Ligaments: ATFP= arcus tendineus fascia pelvis; CL=cardinal ligament; USL=uterosacral ligament; PUL=pubourethral ligament; PB=perineal body; LP= levator plate; LMA=longitudinal muscle of anus; PCM=anterior pubococcygus muscle; PRM= puborectalis muscle; Circular broken lines = pelvic brim.

Moreover, uterine prolapse can be caused by the elongated of cardinal ligament and of utero-sacral ligament. While cystocele can be the result of failed tension of cardinal ligament and arcus tendineus fascia pelvis support. Failed utero-sacral ligament may cause 'posterior fornix syndrome' (urgency, pelvic pain, nocturia, evacuation disorders). Failed perineal body can cause rectocele and manually assisted defecation and can contribute to Descending Perineal Syndrome.

4. POP AND FAECAL INCONTINENCE

7-31% of women with POP have faecal incontinence (FI).^{8,16} Pathophysiology of POP and FI is vaginal delivery, advancing age, increased body-mass index, hysterectomy, chronic straining, normal ageing, abnormalities of connective tissue, connective-tissue repair.⁸ [*LE 5, GR C*].

FI and POP share common risk factors¹⁷ [*LE 2, GR C*]. 2.1% of women with descending perineum have some sign of genital descent with significant correlation between the Jorge incontinence score and degree of genital relaxation ($r_s 0.85$, P < 0.001)¹⁸ [*LE 3, GR C*]. 50% of patients with rectal prolapse also experience FI¹⁹ and 38% have POP.

5. POP AND OBSTRUCTED DEFECATION

18-25% of women with POP report obstructed defecation (OD)²⁰⁻²¹ and 32% of women with OD have POP.²² The pathophysiological mechanisms of OD-POP are unknown²³ [*LE 1, GR A*]. The crux of the matter can be defined with the following questions:

- 1. Does posterior vaginal compartment anatomy correlate with ano-rectal function?
- 2. Does restoring the anatomy of the posterior vaginal compartment improve defecatory function?
- 3. What is the best surgical approach to restoration of posterior vaginal compartment anatomy and defecatory function?

Other than those proposed by the Integral Theory, there are no answers to these three questions. [LE 3, GR C].

Breaks of the recto-vaginal septum cause high rectocele.²⁴ Derangement of uterosacral ligaments starts recto-

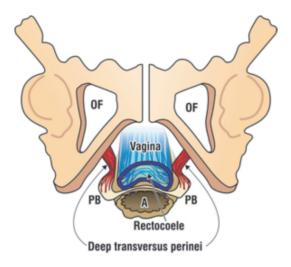

Figure 2. – Pathogenesis of rectocele. Perineal body (PB) components including deep transverse perineal muscles (DTP) are stretched laterally. The anus (A) and rectum protrude into the vagina. OF=obturator fossa. *Surgery*: TFS tape penetrates DTP and approximates the separated PB entities to form a neo central tendon to reduce rectocele and descending perineal syndrome.

rectal intussusception.²⁵ Other than the proposals of the Integral Theory, the role of POP, rectal intussusception and pelvic floor dyssynergia in inducing OD is not known, so it is impossible to suggest the best surgical approach for correction of OD/POP.

6. HOW TO EVALUATE PELVIC ORGAN PROLAPSE

There is no universally accepted anamnestic-clinical method for evaluating POP. The ICS includes urogenital and rectal prolapses²⁶ others the genitalia.¹⁶ Useful validated questionnaires for QOL are the Australian Pelvic Floor Questionnaire.²⁷ [*LE 1, GR B*]. The Pelvic Floor Impact Questionnaire (PFIQ-7),²⁸ Pelvic Floor Distress Inventory (PFDI-20)²⁸ and Pelvic Organ Prolapse/Urinary Incontinence Sexual Questionnaire (PISQ-12)²⁹ [*LE 1, GR B*] and a novel software scoring program³⁰ [*LE 1, GR B*].

The POP-Q system attempts to overcome perceived deficiencies of the Baden and Walker halfway system.³² However the POP-Q itself has been questioned recently, in that it is complex, not easy to administer or teach and not useful for detection of recto-anal intussusception or rectal prolapse.

7. THE ROLE OF IMAGING

Different types of imaging are used in according with the pelvic floor's dysfunctions.

- Pelvic floor imaging is based essentially on:
- Ultrasound evaluation (US)
- Fluoroscopy (voiding cystourethrography, defecography, cystoproctography cystocolpodefecography)
- Pelvic floor MRI. The most diffuse imaging modality of pelvic floor is ultrasound:³³⁻³⁷
- Transperineal ultrasonography (TPUS-called also translabial ultrasound or perineal ultrasound')
- Transvaginal ultrasonography (TVS)
- Endoanal ultrasonography (EAUS).

With TPUS and TVS it is possible to diagnose¹ levator ani damage, avulsion defects, abnormal levator ani contractility and enlarged levator hiatus (ballooning), urethral mobility, urethral vascularity, funneling, bladder neck descent, bladder wall thickness. EAUS is the gold standard to assess anal sphincter integrity.

Fluoroscopy assessments are:³⁸ voiding cystourethrography (VCUG), with or without urodynamic testing; evacuation proctography; cystoproctography and cystocolpoproctography.

With the VCUG it is possible to study bladder: position (e.g. Cystocele), relation to the pubic symphysis, mobility, diverticula and fistulas.

Evacuation proctography is indicated for suspicion of rectal intussusception, rectal prolapse, rectocele or pelvic dyssynergia.

MRI³⁸ is non invasive with no ionizing radiation. Its disadvantages are high cost, need for specialist radiological interpretation, absence of seated position.

In our opinion, US remain the diagnostic procedure of choice to study any POP dysfunction because it is minimally invasive, cost-effective and gives rapid diagnosis.

8. THE MINIMUM/CORRECT WORK-UP FOR POP EVALUATION

The first step of a diagnostic workup is a detailed history. Physical examination, while important, is quite poor for identification of many common pelvic floor problems.³⁹

Also useful are scoring systems, imaging (endoanal US dynamic cystocolpoproctography (DCP), dynamic MRI), functional testing (ano-rectal manometry, pudendal nerve terminal motor latency testing and anorectal electromyog-raphy).

Scoring Systems: Clinical practice relies scores and questionnaires: Australian Pelvic Floor Questionnaire, Pelvic organ prolapse quantification POP-Q, Baden Walker halfway assessment (still in general clinical use), Pelvic Floor Impact Questionnaire (PFIQ-7), Pelvic Floor Distress Inventory (PFDI-20), Pelvic Organ Prolapse/Urinary Incontinence Sexual Questionnaire (PISQ-12), Integral Theory System Questionnaire (ITSQ) and the Three Axial Perineal Evaluation (TAPE) score.

The imaging assessment: increasingly is based on ultrasound. Since defecatory disorders are associated with POP, defecography evaluation is extended by opacifying the small bowel, vagina, and the urinary bladder.⁴⁰

Functional tests: are anorectal manometry, pudendal nerve terminal motor latency testing (PNTMLT) and electromyography.

9. THE UROGYNECOLOGICAL VIEW: THE PARTI-CULAR POINT OF VIEW IN FRONT OF MAIN PROBLEM

Symptoms linked to the bladder storage are USI, frequency, nocturia, urgency, emptying problems. Other symptoms are dyspareunia,vaginal laxity, vaginal bulging pelvic pressure, splinting/digitation, pain, acute or chronic, bladder, urethral pain, vulva or vaginal pain, pelvic or perineal or pudendal pain.

What are the signs to search during the examination of a patients with symptoms of urogynecologic clinical practice? The first steps history taking and clinical evaluation;⁴²⁻⁴⁴ examining with a full bladder for urine on coughing (stress incontinence), a cotton swab test for bladder neck hypermobility.⁴⁵ Vaginal examination seeks anomalies of vulva (e.g. cysts, infections, tumors, atrophic changes), ure-thra (e.g. mucosal prolapse, urethral caruncle and diverticulum), vagina (length, mobility, scarring), pain, and estrogenization, scars (e.g. perianal, peri-vulval), muscle function (normal active, overactive, underactive and non-functioning), puborvesical muscle or avulsion injury, perineal descent during the valsalva the perineum shows a downward movement, low anal canal resting tone, inward scar or fistula within the vagina, rectocele and rectal intussusception. The examination must be conducted in any position which better displays the prolapse.

In POP-Q staging, the hymen is the fixed point of reference for prolapse: anterior vaginal wall, uterus (cervix), apex of vagina (vaginal vault or cuff scar after hysterectomy), posterior vaginal wall.³¹

- Stage 0: No prolapse is demonstrated
- Stage I: Most distal portion of the prolapse is more than 1 cm above the level of the hymen
- Stage II: Most distal portion of the prolapse is 1 cm or less proximal to or distal to the plane of the hymen
- Stage III: The most distal portion of the prolapse is more than 1 cm below the plane of the hymen
- Stage IV: Complete eversion of the total length of the lower genital tract is demonstrated.

What kind of investigations are usually used in clinical practice of urogynecologic patients? Other than the Integral Theory System Questionnaire (ITSQ), there is no evidence that the use of questionnaires has any impact on treatment outcomes [*LE 3*, *GR B*]. Voiding diaries assist symptom quantification [LE 3-GR B]. There is a poor correlation between UI symptoms and urodynamic findings.

The most diffuse imaging modality is ultrasound.³³⁻³⁶ Fluoroscopy has indications³⁸ as does dynamic-MRI.

What are the most common diseases in urogynecological clinical practice? At first evaluation, these are USI (72%), POP (61%), detrusor overactivity (13%-40%), bladder oversensitivity (10-13%) and voiding dysfunctions.

10. THE ROLE OF CONSERVATIVE TREATMENT

Women are not aware of prolapse until their bulge extends beyond their introitus.46 Initial management is conservative47 pessary and pelvic floor muscle exercises48 typically for patients > 65 years 49-50 [LE 1, GR A]. With pessaries patients experiences significant improvement (P=0.045, Wilcoxon signed rank test) [LE 5, GR C]. There is little empirical evidence available regarding PFR effectiveness.⁵¹ Many patients abandon their exercise regimen over time.52,53 PFMT effects on urinary and fecal incontinence is different because the long-term success rate is well defined in both diseases (67%⁵⁴ and 53%,⁵⁵ respectively). PFR is recommended as the first-line treatment for stress, urge, or mixed incontinence in women of all ages.56 Rehabilitative treatment may be considered a first-line option for patients with faecal incontinence not responding to dietary modification or medication.57 OD treated by conservative/rehabilitative treatment can result in long-term success rate of 50% [LE 1, GR A].58,59,60

11. THE SURGEON'S ROLE IN TREATMENT OF POP

Surgery for POP can be approached vaginally, abdominally, laparoscopically, robotically:^{61,62} anterior colporrhaphy, with or without synthetic graft; vaginal hysterectomy with uterosacral; posterior native tissue colporrhaphy; posthysterectomy apical prolapse with abdominal sacrocolpopexy. Anterior native tissue colporrhaphy has recurrence rates, up to 50%. Current evidence does not clearly support this approach to anterior compartment repair.⁶³⁻⁶⁷

The graft material most commonly in use for cystocele repair is polypropylene mesh, Amid Type 1.^{68,69} The poste-

rior compartment is more successfully repaired with native tissue colporrhaphy with 80% cure rates. Mesh in the posterior compartment is not supported by current evidence.⁷⁰⁻⁷² Apical prolapse rarely occurs in isolation; repair is often combined one or both other compartments.

Transvaginal uterosacral ligament suspension can be performed either as an intra-peritoneal or extra-peritoneal vaginal procedure. A meta-analysis of transvaginal uterosacral ligament suspension reported successful apical outcome in 98%, median follow-up of 25 months.⁷³ Ureteric injury/kinking, was reported in 11%.⁷⁴⁻⁷⁶ Success for the vaginal cuff is reported at 95% at 2 years.⁷⁷ The McCall culdoplasty anchors the distal uterosacral ligament pedicles to the vaginal vault.⁷⁸

Sacrospinous ligament vault suspension inserts sutures into the sacrospinous ligament.^{79,80} The Manchester repair is another option. The Gynecare Prolift reported 1 year success rates between 82 and 86%.⁸¹ Colpocleisis is an obliterative vaginal prolapse procedure performed with an aggressive perineorrhaphy.⁸² Abdominal sacrocolpopexy can be performed open, laparoscopically or with the aid of a robotic device. This approach maintains adequate vaginal length and sexual function. Reported success rates for all compartments are 78–100%, with mesh exposure in 3.4%.^{83,84} Short-term results are encouraging with 88% success at 1 year, but no long-term data regarding durability are available.

12. SACROCOLPOPEXY AND RECTOPEXY

Sacrocolpopexy is considered the choice of treatment for [LE 2a, GR B]:⁸⁵⁻⁸⁷

- apical compartment disorders in associations or not with others concomitant defects as rectocele, enterocele or complete rectal prolapse;
- apical defects in young woman and patient who wish to remain sexually active.

Sacrocolpopexy use synthetic mesh or biologic mesh as xenografts (porcine dermis or bovine tissues) and allografts (cadaveric fascia) meshes to correct apical and/or advanced anterior wall prolapse.¹¹³

Recurrence rates of abdominal sacrocolpopexy (ASP) range from 0% to 22%^{85,86} [*LE 2a, GR B*]. When compared to sacrospinous ligament fixation (SSLF) and uterosacral ligament suspension (USLS), ASP has greater durability, lower rate of recurrence of vault prolapse and less dyspareunia compared with vaginal sacrospinous colpopexy⁷¹ [*LE 1a, GR A*].

Xenograft mesh has greater probability of operation failure than polypropylene mesh *[LE 1b, GR A].*⁸⁸ Polypropylene mesh has an erosion risk that ranges from 3.4% to 10.5% after ASP; polyester mesh use has an increased risk of mesh erosion *[LE 1b, GR A].*⁸⁹

Laparoscopic and robotic assisted rectopexy have lower blood loss quicker recovery, less pain and shorter hospital stay [*LE 1a*, *GR A*].

Robotic Sacrocolpopexy has a longer operation time and is more expensive.⁷¹ The last review of Cochrane comparing laparoscopic sacral-colpopexy with open and robotic techniques showed no decisive outcomes⁷¹ [*LE 1a*, *GR A*].

Women with prolapse can present with contemporaneous urinary incontinence, obstructed defecation and sexual dys-function.⁸⁵ In a multicenter randomized controlled trial of prophylactic Burch retropubic-urethropexy at the time of ASC, patients after Burch urethropexy showed significantly decreased risk of SUI post operatively⁹⁰ [*LE 1b*, *GR A*].

Concomitant correction of rectocele may improve the symptoms of obstructed defecation [LE 1b, GR A].⁷¹

Rectopexy: two alternative perineal approach are described for external rectal prolapse: the Delorme and Altemeir procedure. Rectopexy consists of mobilization and fixation of rectum to the sacral promontory with suture or mesh.⁹¹

A Cochrane review of 12 randomized trials with 380 patients showed no better outcomes for one treatment over another *[LE 1a, GR A].*⁹² Ventral and posterior rectopexy associated with sigmoid resection have less postoperative constipation and with better outcomes regarding ODS. Recurrence rate after abdominal rectum mobilization-only does not differ with others types of procedures and this procedure has a recurrence rate of 28.9% at 10 years of FU⁹³ *[LE 2b, GR B].*

According to Bordeianou,⁹¹ patients with complete rectal prolapse and constipation are candidates for sigmoid resection *[LE 5, GR c]*.

In patients with preoperative findings of low resting pressure on anorectal manometry at the moment of rectopexy the division of lateral ligaments is recommended; it reduce frequency of defecation, doubling total and segmental colonic transit times⁹⁴ [*LE 1b*, *GR A*].

Laparoscopic rectopexy has less post operative morbidity and shorter hospital stay⁹⁴⁻⁹⁶ [*LE 1a, GR A*] but there are limitations [*LE 3b, GR B*].⁹⁷ To date there is not sufficient evidence to utilize robotic surgery for this type of procedure.⁹¹

13. THE PEXIES ARE THE GOLD STANDARD FOR ANY POP REPAIR? HAVE WE A CORRECT AN-SWER?

Up to now this question has no answer.

Which surgical option should be chosen? Laparoscopic and laparotomic pexies have the lowest morbidity and recurrence rate.^{107,113,130-133} Despite the FDA report, transvaginal surgery with mesh can be safely performed in elderly.^{85,98}

Another very interesting procedure is the TFS technique described by Petros.⁹⁹ It is a very minimal method which reaches high level of cure of symptoms but without a powerful statistical evidence up to now.

As per the TFS technique, the placement of a TFS sling through the uterosacral ligaments to suspend the rectum from above and through the two parts of perineal body to support it from below is reported to have great results but without level 1 evidence.¹⁰⁰

Last, even if the encircling of the anus with a prosthesis¹⁰¹ surrounding the sphincter has high recurrence rate, it could be useful in elderly patients with rectal prolapse who can't undergo major surgery. [*LE 4*, *GR C*]

14. POP REPAIR AFTER THE FDA WARNING. WHAT IS OUR SURGICAL APPROACH AND WHAT HAP-PENED AFTER THE WARNING?

To date are there any recommendations on the use of meshes? Regardless of the medical-legal controversies, the use of prostheses remains an appropriate treatment for many patients.^{102,103} Some recommendations are the following *[LE 3, GR C]*:

- before using meshes it is fundamental to inform patients on risks, benefits, surgical and non-surgical alternatives¹⁰²⁻¹⁰⁵
- the routine use of biological material is not advisable as it seem to have no real benefit¹⁰⁶⁻¹⁰⁸
- heavier weight prostheses are reported to shrink more often than lower weight ones¹⁰⁸

- In vaginal surgery macroporous monofilament polypropylene should be the choice while polyester prostheses frequently have been linked to erosion complications¹⁰⁸
- due to the pressure of industries there is a huge number of different prostheses, and the surgeon is required to have a specific skill for each different product¹⁰⁹
- a careful patient selection is crucial as individual factors may compromise the outcome (for example smoking, diabetes)
- new products must not be assumed to have an equal or improved safety and efficacy until long term data are available¹⁰²
- it is of paramount importance to continue to collect follow-up data, with the aim of reviewing long term outcomes¹⁰²

What is still lacking? Multicentre randomised controlled trials with a longer follow-up and a sufficient power are required to evaluate and compare the different surgical procedures.

15. SHRINKAGE/EROSION OF IMPLANTED MATERI-AL. COMPLICATIONS EVALUATION AND MAN-AGEMENT. WHICH ARE THE MORE COMMON COMPLICATIONS?

Erosion is different from an extrusion which is the gradual passage of mesh out of the epithelium. The rate of erosions after vaginal surgery ranges between 5 and 19% and occurs in 3% of laparotomic sacrocolpopexies.¹⁰³⁻¹⁰⁵ Other adverse events are vaginal or pelvic pain (4-11%), dyspareunia(1-3%), rectal injuries (<0,5%).¹¹⁰⁻¹¹³

The high variability of data in the literature confounds the incidence of complications.

Is there any way to avoid complications? The experience of the surgeon is directly linked to the safety and efficacy of the procedure, and inversely linked to incidence of adverse events.⁹⁸ *[LE 3-4, GR B].*

It is better to avoid the use of a polyester meshes.¹¹¹ [*GR B*]. Medical therapy with estrogen before and after surgery does not improve outcomes.¹¹¹ [*GR B*]

Which are the treatment options for complications? De novo symptoms (vaginal and pelvic pain, spotting, dyspareunia, voiding dysfunctions) usually disappear within six weeks after surgery. Uncomplicated mesh erosions, (<5 mm), can be initially treated conservatively. Surgical options are partial office excision of a small exposure <5mm or in the operating room when >5mm. Removal of a great portion of the prosthesis is indicated if a previous treatment has failed or in presence of an infection or fistula.

Shrinkage/contraction of the vaginal mesh can lead to contraction band or a stricture of the vagina. Unfortunately, excision is not always effective. With voiding dysfunction simple transection of the sling without excision usually improves symptoms.^{110-112, 114} [*LE 4, GR C*]

REFERENCES

- Stoker J. Anorectal and pelvic floor anatomy Best Practice & Research Clinical Gastroenterology 2009; 23: 463-475.
- 2. Yavagal S, de Farias TF, Medina CA, Takacs P. Normal Vulvovaginal, Perineal, and Pelvic Anatomy with Reconstructive Considerations Seminars in plastic surgery/volume 2011; 25: 2.
- Kearney R, Sawhney R, DeLancey JOL. LevatorAni Muscle Anatomy Evaluated by Origin-Insertion Pairs ObstetGynecol 2004; 104: 168-73.
- 4. Oelrich TM. The striated urogenital muscle in the female. Anat Rec 1983; 205: 223-32.

- Dorschner W, Biesold M, Schmidt F, et al. The dispute about the external sphincter and the urogenital diaphragm. J Urol 1999; 162: 1942-5.
- Schrum S, van der Horst C, Kuhtz-Buschbeck JP. Motor Cortical Representation of the Pelvic Floor Muscles. The Journal of Urology 2011; 186: 185-190.
- Schaffer JI, Wai CY, Boreham MK. Etiology of pelvic organ prolapse. Clin Obstet Gynecol. 2005 Sep;48:639-47
- Jelovsek JE, Maher C, Barber MD. Pelvic organ prolapse. Lancet. 2007; 369(9566): 1027-38.
- Krogh K, Christensen P. Neurogenic colorectal and pelvic floor dysfunction. Best Pract Res Clin Gastroenterol. 2009; 23: 531-43.
- Strinic T, Vulic M, Tomic S, Capkun V, Stipic I, Alujevic I. Matrix metalloproteinases-1, -2 expression in uterosacral ligaments from women with pelvic organ prolapse. Maturitas. 2009; 64: 132-5.
- Chen B, Yeh J. Alterations in Connective Tissue Metabolism in Stress Incontinence and Prolapse. J Urol. 2011; 186:1768-7.
- Ward RM, Velez Edwards DR, Edwards T, Giri A, Jerome RN, Wu JM. Genetic epidemiology of pelvic organ prolapse: a systematic review. Am J Obstet Gynecol. 2014; 211: 326-35.
- Allen-Brady K, Cannon-Albright LA, Farnham JM, Norton PA. Evidence for pelvic organ prolapse predisposition genes on chromosomes 10 and 17. Am J Obstet Gynecol. 2014; available online Dec 31.
- 14. Petros PEP Chapter 4 Reconstructive Surgery, in The Female Pelvic Floor, Function, Dysfunction and Management According to the Integral Theory, 3rd Ed. 2010, Springer Heidelberg, 118-218.
- Wagenlehner FM, Del Amo E, Santoro G, Petros P: Perineal body repair in patients with 3rd degree rectocele. A critical analysis of the tissue fixation system. Colorectal Dis 2013; 15: 760-765.
- 16. Rortveit G,Subak LL, Thom DH, Creasman JM, Vittinghoff E, Van Den Eeden SK, Brown JS. Urinary incontinence, fecal incontinence and pelvic organ prolapse in a populationbased racially diverse cohort: prevalence and risk factors. Female Pelvic Med Reconstr Surg. 2010; 16: 278-83.
- Bump RC, Norton PA. Epidemiology and natural history of pelvic floor dysfunction. Obstet Gynecol Clin North Am 1998; 25: 723-46.
- Pucciani F, Boni D, Perna F, Bassotti G, Bellini M. Descending perineum syndrome: are abdominal hysterectomy and bowel habits linked? Dis Colon Rectum 2005; 48: 2094-99.
- Bordeianou L, Rockwood T, Baxter N, Lowry A, Mellgren A, Parker S. Does incontinence severity correlate with quality of life? Prospective analysis of 502 consecutive patients. Colorectal Dis 2008; 10: 273-79.
- 20. Bradley CS, Brown MB, Cundiff GW, Goode PS, Kenton KS, Nygaard IE, Whitehead WE, Wren PA, Weber AM; Pelvic Floor Disorders Network. Bowel symptoms in women planning surgery for pelvic organ prolapse. Am J ObstetGynecol 2006; 195: 1814-19.
- Whitcomb EL, Lukacz ES, Lawrence JM, Nager CW, Luber KM. Prevalence of defecatory dysfunction in women with and without pelvic floor disorders. Female Pelvic Med Reconstr Surg 2009; 15:179-87.
- Pucciani F, Raggioli M, Ringressi MN. Obstructed defecation: what is the role of rehabilitation? Colorectal Dis 2012; 14: 474-79.
- Grimes CL, Lukacz ES. Posterior vaginal compartment prolapse and defecatory dysfunction: are they related? Int Urogynecol J 2012; 23: 537-51.
- 24. DeLancey JOL. Structural anatomy of the posterior pelvic compartment as it relates to rectocele. Am J ObstetGynecol 1999; 180: 815-23.
- 25. Abendstein B, Petros P. Role of the uterosacral ligaments in the causation of rectal intussusception, abnormal bowel emptying, and fecal incontinence. A prospective study. Pelviperineology 2008; 27: 118-121.
- 26. Abrams P, Andersson KE, Birder L et al. Members of Committees; Fourth International Consultation on Incontinence. Fourth international consultation on incontinence recommendations of the international scientific committee: evaluation and treatment of urinary incontinence,

pelvic organ prolapse, and fecal incontinence. Neurourol Urodyn 2010; 29: 213-40.

- Baessler K, O'Neill SM, Maher CF, Battistutta D. A validated self-administered female pelvic floor questionnaire. Int Urogynecol J 2010; 21: 163-172.
- Barber MD, Walters MD, Bump RC. Short forms of two condition-specific quality-of-life questionnaires for women with pelvic floor disorders (PFDI-20 and PFIQ-7). Am J Obstet Gynecol. 2005; 193: 103-13.
- 29. Rogers RG, Coates KW, Kammerer-Doak D, Khalsa S, Qualls CA short form of the Pelvic Organ Prolapse/Urinary Incontinence Sexual Questionnaire (PISQ-12). Int Urogynecol J Pelvic Floor Dysfunct. 2003; 14: 164-8.
- 30. Altomare DF1, Di Lena M, Giuratrabocchetta S, Giannini I, Falagario M, Zbar AP, Rockwood T.The Three Axial Perineal Evaluation (TAPE) score: a new scoring system for comprehensive evaluation of pelvic floor function. Colorectal Dis. 2014; 16: 459-68.
- Bump RC, Mattiasson A, Bo K, Brubaker L, DeLancey JOL, Klarscov P, Shull BL, Smith ARB. The standardization of terminology of female pelvic organ prolapse and pelvic floor dysfunction. Am J ObstetGynaecol 1996; 175: 10-7.
- 32. Baden WF, Walker TA. Statistical evaluation of vaginal relaxation.Clin Obstet Gynecol 1972; 15: 1070-2.
- 33. Santoro GA, Wieczorek AP, Dietz HP, Mellgren A, Sultan AH, Shobeiri SA et al. State of the art: an integrated approach to pelvic floor ultrasonography Ultrasound Obstet Gynecol 2011; 37: 381-396.
- 34. Santoro GA, Wieczorek AP, Stankiewicz A, Wozniak MM, Bogusiewicz M, Rechbereger T. High-resolution threedimensional endovaginal ultrasonography in the assessment of pelvic floor anatomy: a preliminary study. Int Urogynecol J 2009; 20: 1213-1222.
- 35. Dietz HP, Steensma AB. Posterior compartment prolapse on two-dimensional and three-dimensional pelvic floor ultrasound: the distinction between true rectocele, perineal hypermobility and enterocele. Ultrasound Obstet Gynecol 2005; 26: 73-77.
- Dietz HP. Pelvic floor ultrasound: a review. Am J Obstet Gynecol 2010; 202: 321-334.
- 37. G.A. Santoro, A.P. Wieczorek, C.I. Bartram. Pelvic Floor Disorders Imaging and Multidisciplinary Approach to Management. © Springer Verlag Italia 2010.
- Woodfield CA, Krishnamoorthy S, Hampton BS, BrodyJM. Imaging Pelvic Floor Disorders: Trend Toward Comprehensive MRI. AJR 2010; 194: 1640-1649.
- McNevin MS. Overview of pelvic floor disorders. Surg Clin North Am. 2010; 90: 195-205.
- 40. Kelvin FM, Hale DS, Maglinte DD, Patten BJ, Benson JT. Female pelvic organ prolapse: diagnostic contribution of dynamic cystoproctography and comparison with physical examination. Am J Roentgenol 1999; 173: 31-37.
- Ricciardi R, Mellgren AF, Madoff RD, et al. The utility of pudendal nerve terminal motor latencies in idiopathic incontinence. Dis Colon Rectum 2006; 49: 852-7.
- 42. Haylen BT, de Ridder D, Freeman RM, Swift SE, Berghmans B, Lee J, Monga A et al.An International Urogynecological Association/International Continence Society joint report on the terminology for female pelvic floor dysfunction. Int Urogynecol J. 2010; 21: 5-26.
- 43. Farouk El Sayed R. The urogynecological side of pelvic floor MRI:the clinician's needs and the radiologist's role.Abdom Imaging. 2013; 38: 912-29.
- 44. Lucas MG, Bedretdinova D, Bosch JLHR, Burkhard F, Cruz F et al Guidelines on Urinary Incontinence © European Association of Urology 2014.
- 45. McCarthy TA Medical history and physical examination. In: Ostergard DR, Bent AE (eds) Urogynecology and urodynamics: theory and practice, 3rd edn. Baltimore: Williams & Wilkins, 1991; 99-101.
- 46. Swift SE, Tate SB, Nicholas J. Correlation of symptoms with degree of pelvic organ support in a general population ofwomen: what is pelvic organ prolapse? Am J Obstet Gyn. 2003; 189: 372-7.
- Culligan PJ. Nonsurgical management of pelvic organ prolapse. Obstet Gynecol. 2012; 119: 852-60.
- 48. Handa VL, Jones M. Do pessaries prevent the progression of

pelvic organ prolapse? Int Urogynecol J Pelvic Floor Dysfunct 2002; 13: 349-51.

- Friedman S, Sandhu S, Wang C, Mikhail M, Banks E. Factors influencing long-term pessary use. Int Urogynecol J 2010; 21: 673-8.
- Clemons JL, Aguilar VC, Tillinghast TA, Jackson ND, Myers DL. Risk factors associated with an unsuccessful pessary fitting trial in women with pelvic organ prolapse. Am J Obstet Gynecol 2004; 190: 345-50.
- Burgio KL. Pelvic floor muscle training for pelvic organ prolapse. Lancet 2014; 383:760-62.
- 52. Shobeiri SA, Santiago AC. Randomised controlled trial. Individualised pelvic floor muscle training is an effective conservative treatment in women with pelvic organ prolapse Evid Based Med 2014; 19: 213.
- Bo K, Kvarstein NI. Lower urinary tract symptoms and pelvic floor muscle exercises after 15 years. ObstetGynecol 2005; 105: 999-1005.
- 54. Dumoulin C, Hay-Smith J, Habée-Séguin GM, Mercier J. Pelvic floor muscle training versus no treatment, or inactive control treatments, for urinary incontinence in women: A short version Cochrane systematic review with meta-analysis. Neurourol Urodyn. 2014 Nov 18. doi: 10.1002/nau. 22700.
- 55. Heymen S, Scarlett Y, Jones K, Ringel Y, Drossman D, Whitehead WE. Randomized controlled trial shows biofeedback to be superior to pelvic floor exercises for fecal incontinence. Dis Colon Rectum 2009; 52: 1730-37.
- 56. Moore K, Dumoulin C, Bradley C.Adult conservative management. In: P Abrams, L Cardozo, S Khoury, A Wein (Eds.), Incontinence, 5th International Consultation on Incontinence, Health Publications, Plymbridge 2013: 1101-1127.
- 57. Tjandra JJ, Dykes SL, Kumar RR, Ellis CN, Gregorcyk SG, Hyman NH, Buie WD, and the Standards Practice Task Force of The American Society of Colon and Rectal Surgeons Practice Parameters for the Treatmentof Fecal Incontinence. Dis Colon Rectum 2007; 50: 1497-1507.
- Pucciani F, Raggioli M, Ringressi MN. Obstructed defecation: what is the role of rehabilitation? Colorectal Dis 2012; 14: 474-79.
- 59. Chiarioni G, Whitehead WE, Pezza V, Morelli A, Bassotti G. Biofeedback is superior to laxatives for normal transit constipation due to pelvic floor dyssynergia. Gastroenterology 2006; 130: 657-64.
- Rao SS, Seaton K, Miller M, Brown K, Nygaard I, Stumbo P, Zimmerman B, Schulze K. Randomized controlled trial of biofeedback, sham feedback, and standard therapy for dyssynergic defecation. Clin Gastroenterol Hepatol 2007; 5:331-38.
- Aponte MM, Rosenblum N. Repair of pelvic organ prolapse: what is the goal? Curr Urol Rep. 2014; 15: 385.
- Cvach K, Dwyer P. Surgical management of pelvic organ prolapse: abdominal and vaginal approaches. World J Urol. 2012; 30: 471-7.
- Dwyer PL, O'Reilly BA. Transvaginal repair of anterior and posterior compartment prolapse with Atrium polypropylene mesh. BJOG 2004; 111: 831-836.
- 64. Demirci F, Ozdemir I, Somunkiran A, Gul OK, Gul B, Doyran GD () Abdominal paravaginal defect repair in the treatment of paravaginal defect and urodynamic stress incontinence. J Obstet Gynaecol 2007; 27: 601-604.
- 65. Shippey SH, Quiroz LH, Sanses TV, Knoepp LR, Cundiff GW, Handa VL. Anatomic outcomes of abdominal sacrocolpopexy with or without paravaginal repair. Int Urogynecol J 2010; 21 :279-283.
- 66. Viana R, Colaco J, Vieira A, Goncalves V, Retto H. Cystocele – vaginal approach to repairing paravaginal fascial defects. Int Urogynecol J Pelvic Floor Dysfunct 2006; 17: 621-623.
- 67. Morse AN, O'Dell KK, Howard AE, Baker SP, Aronson MP, Young SB. Midline anterior repair alone vs anterior repair plus vaginal paravaginal repair: a comparison of anatomic and quality of life outcomes. Int Urogynecol J Pelvic Floor Dysfunct 2007; 18: 245-249.
- Dwyer P. Evolution of biological and synthetic grafts in reconstructive pelvic surgery. Int Urogynecol J 2006; 17:10-15.
- Moore RD, Beyer RD, Jacoby K, Freedman SJ, McCammon KA, Gambla MT. Prospective multicenter trial assessing type

I, polypropylene mesh placed via transobturator route for the treatment of anterior vaginal prolapse with 2-year follow-up. Int Urogynecol J 2010; 21: 545-552.

- 70. Cundiff GW, Fenner D; Evaluation and treatment of women with rectocele: focus on associated defecatory and sexual dysfunction. Obstet Gynecol 2004; 104: 1403-1421.
- Paraiso MF, Barber MD, Muir TW, Walters MD; Rectocele repair: a randomized trial of three surgical techniques including graft augmentation. Am J Obstet Gynecol 2006; 195: 1762-1771.
- Murphy M. Clinical practice guidelines on vaginal graft use from the society of gynecologic surgeons. Obstet Gynecol 2008; 112: 1123-1130.
- Margulies RU, Rogers MA, Morgan DM. Outcomes of transvaginal uterosacral ligament suspension: systematic review and metaanalysis. Am J Obstet Gynecol 2010; 202: 124-1341.
- 74. Barber MD, Visco AG, Weidner AC, Amundsen CL, Bump RC. Bilateral uterosacral ligament vaginal vault suspension with site-specific endopelvic fascia defect repair for treatment of pelvic organ prolapse. Am J Obstet Gynecol 2000; 183: 1402-1410.
- Buller JL, Thompson JR, Cundiff GW, Krueger Sullivan L, Ybarra MA, Bent AE. Uterosacral ligament: description of anatomic relationships to optimize surgical safety. Obstet Gynecol 2001; 97: 873-879.
- 76. Dwyer PL, Fatton B; Bilateral extraperitoneal uterosacral suspension: a new approach to correct posthysterectomy vaginal vault prolapse. Int Urogynecol J Pelvic Floor Dysfunct 2008; 19: 283-292.
- 77. Fatton B, Dwyer PL, Achtari C, Tan PK. Bilateral extraperitoneal uterosacral vaginal vault suspension: a 2-year followup longitudinal case series of 123 patients. Int Urogynecol J Pelvic Floor Dysfunct 2009; 20: 427-434.
- McCall M. Posterior culdeplasty; surgical correction of enterocele during vaginal hysterectomy: a preliminary report. Obstet Gynecol 1957; 10: 595-602.
- 79. Richter K, Albrich W. Long-term results following fixation of the vagina on the sacrospinal ligament by the vaginal route (vaginaefixatio sacrospinalis vaginalis). Am J Obstet Gynecol 1981; 141: 811-816.
- Goldberg RP, Tomezsko JE, Winkler HA, Koduri S, Culligan PJ, Sand PK. Anterior or posterior sacrospinous vaginal vault suspension: long-term anatomic and functional evaluation. Obstet Gynecol 2001; 98: 199-204.
- Elmer C, Altman D, Engh ME, Axelsen S, Vayrynen T, Falconer C. Trocar-guided transvaginal mesh repair of pelvic organ prolapse. Obstet Gynecol 2009; 113: 117-126.
- Abbasy S, Kenton K. Obliterative procedures for pelvic organ prolapse. Clin Obstet Gynecol 2010; 53: 86-98.
- Nygaard IE, McCreery R, Brubaker L, Connolly A, Cundiff G, Weber AM et al. Abdominal sacrocolpopexy: a comprehensive review. Obstet Gynecol 2004; 104: 805-823.
- Lowenstein L, Fitz A, Kenton K, FitzGerald MP, Mueller ER, Brubaker L. Transabdominal uterosacral suspension: outcomes and complications. Am J Obstet Gynecol 2009; 200: 656 e1-656 e5.
- Siddiqui NY, Edenfield AL. Clinical challenges in the management of vaginal prolapse. Int J Womens Health. 2014;6:83-94.
- Crisp CC, Book NM, Smith AL, et al. Body image, regret, and satisfaction following colpocleisis. Am J ObstetGynecol. Epub May 9, 2013.
- Fitzgerald MP, Richter HE, Bradley CS, et al. Pelvic support, pelvic symptoms, and patient satisfaction after colpocleisis. IntUrogynecol J PelvicFloorDysfunct. 2008; 19(12): 1603-1609.
- Culligan PJ, Blackwell L, Goldsmith LJ, Graham CA, Rogers A, Heit MH. A randomized controlled trial comparing fascia lata and synthetic mesh for sacral colpopexy. ObstetGynecol. 2005; 106(1): 29-37.
- Cundiff GW, Varner E, Visco AG, et al. Risk factors for mesh/suture erosion following sacral colpopexy. Am J ObstetGynecol. 2008; 199(6): 688. e1–e5.
- Brubaker L, Cundiff GW, Fine P, et al. Abdominal sacrocolpopexy with Burch colposuspension to reduce urinary stress incontinence. N Engl J Med. 2006; 354(15): 1557-1566.

- Bordeianou L, Hicks CW, Kaiser AM, Alavi K, Sudan R, Wise PE. Rectal Prolapse: An Overview of Clinical Features, Diagnosis, and Patient-Specific Management Strategies J GastrointestSurg 2014; 18: 1059-1069.
- Tou S, Brown SR, Malik AI and Nelson RL. Surgery for complete rectal prolapse in adults. Cochrane Database Syst Rev (4): CD001758. doi: 4: CD001758, 2008.
- 93. Raftopoulos Y, Senagore AJ, Di Giuro G, Bergamaschi R and Rectal Prolapse Recurrence Study Group. Recurrence rates after abdominal surgery for complete rectal prolapse: a multicenter pooled analysis of 643 individual patient data. Dis Colon Rectum 2005; 48: 1200-1206.
- Mollen RM, Kuijpers JH and van Hoek F. Effects of rectal mobilization and lateral ligaments division on colonic and anorectal function. Dis Colon Rectum 2000; 43: 1283-1287.
- 95. Sileri P, Franceschilli L, de Luca E, Lazzaro S, Angelucci GP, Fiaschetti V, Pasecenic C and Gaspari AL. Laparoscopic ventral rectopexy for internal rectal prolapse using biological mesh: postoperative and short-term functional results. J GastrointestSurg 2012; 16: 622-628.
- 96. Schwenk W, Haase O, Neudecker J and Muller JM. Short term benefits for laparoscopic colorectal resection. Cochrane Database Syst Rev (3): 3: CD003145, 2005.
- 97. Heemskerk J, de Hoog DE, van Gemert WG, Baeten CG, Greve JW and Bouvy ND. Robot-assisted vs. conventional laparoscopic rectopexy for rectal prolapse: a comparative study on costs and time. Dis Colon Rectum 2007; 50: 11: 1825-1830.
- Chermansky CJ, Winters JC. Complications of vaginal mesh surgery. Curr Opin Urol 2012; 22:287-291
- 99. Petros P, Inoue H. Transvaginal perineal body repair for low rectocele. Tech Coloproctol. 2013;17:449-454.
- 100. La Torre F, Velluti F, Farina A et al. Use of anal sling in the treatment of faecal incontinence. Pelviperineology. 2013; 32: 9-13.
- 101. Haverfield ME. A pilot study: The anal sphincter support procedure for the treatment of anal incontinence. Pelviperineology. 2007; 26: 108-111.
- 102. Ellington DR, Richter HE Indications, contraindications, and complications of mesh in surgical treatmentof pelvic organ prolapse. Clin Obstet Gynecol 2013; 56: 276-288.
- 103. Van Geelen JM, Dwyer PL. Where to for pelvic organ prolapse treatment after the FDA pronouncements? A systematic review of the recent literature. Int Urogynecol J 2013; 24: 707-718.
- 104. Mucowski SJ, Jurnalov C, Phelps JY. Use of vaginal mesh in the face of recent FDA warnings andlitigation. Am J ObstetGynecol 2010; 203: 103.e1-103. e4.
- Patel BN, Lucioni A, Kobashi KC. Anterior pelvic organ prolapse repair using synthetic mesh. CurrUrol Rep 2012; 13: 211-215.
- Cox A, Herschorn S. Evaluation of current biologic meshes in pelvic organ prolapse repair. Curr Urol Rep 2012;13:247-255.
- 107. Yurteri-Kaplan LA, Gutman RE The use of biological materials in urogynecologic reconstruction: asystematic review. Plast Reconstr Surg 2012; 130: 242S-253S.
- 108. Mercer-Jones MA, D'Hoore A, Dixon AR, Lehur P, Lindsey I, Mellgren A, Stevenson AR.Consensus onventral rectopexy: report of a panel of experts. Colorectal Dis 2014; 16:82-88.
- 109. Nosti PA, Iglesia CB. Medicolegal issues surrounding devices and mesh for surgical treatmentof prolapse and incontinence. Clin Obstet Gynecol 2013; 56: 221-228.
- Barber MD. Surgical techniques for removing problematic mesh. Clin Obstet Gynecol 2013; 56: 289-302.
- 111. Deffieux X, Letouzey V, Savary D, Sentilhes L, Agostini A, Mares P, Pierre F; French College of Obstetrics and Gynecology (CNGOF). Prevention of complications related to the use of prosthetic meshes in prolapsed surgery: guidelines for clinical practice. Eur J Obstet Gynecol Reprod Biol 2012; 165: 170-180.
- 112. Ellington DR, Richter HE. The role of vaginal mesh procedures in pelvic organ prolapse surgery in view of complication risk. Obstetrics and Gynecology International. 2013; 2013:356960.
- 113. Feiner B, Jelovsek JE, Maher C. Efficacy and safety of transvaginal mesh kits in the treatment of prolapse of the vaginal apex: a systematic review. BJOG 2009; 116: 15-24.

114. Hammett J, Peters A, Trowbridge E, Hullfish K. Short-term surgical outcomes and characteristics of patients with mesh complications from pelvic organ prolapse and stress urinary incontinence surgery. Int Urogynecol J 2014; 25: 465-470.

Correspondence to: E-mail: pp@kvinno.com

COMMENTARY

Moving forward

I read the Review and Consensus statement (POP Working Group) by La Torre et al. with great interest. The article raises further questions with regards to the treatment of pelvic organ prolapse. This commentary aims to ask those specific questions and suggest potential ways forward.

Traditionally, the management of pelvic floor dysfunction has been divided into three separate specialties, namely urology, gynaecology and coloproctology. Patients frequently present to the specialty responsible for their most overriding symptom, while their other symptoms may never be discovered or may be ignored. As a result symptoms which frequently occur together, probably with a common origin are considered separate issues and independent causes and treatments are hypothesised and recommended.

The questions for which we should be seeking answers are as follows:

1. How should patients presenting with pelvic organ dysfunction be assessed?

In the well written article by La Torre et al it is clear that it has been written from a colorectal perspective. It focuses on faecal incontinence, rectocoele and obstructed defecation and further on in the manuscript describes urogynaecological symptoms as a separate issue.

In my opinion and from my experience of managing these patients, all of these symptoms need to be brought together and evaluated as a whole. Manning et al¹ described clear relationships between urinary tract abnormalities and faecal incontinence. The same group also demonstrated the relationship between urinary tract abnormalities, chronic constipation and obstructed defecation.² If we are to make significant progress in the management of patients with these problems it is no longer possible to consider symptoms in isolation.

It is therefore incumbent on any specialist wishing to evaluate a patient with pelvic organ dysfunction, as stated in the article, to take a full history of all urinary symptoms (stress urinary incontinence, urinary urgency and urge incontinence, urinary stream patterns and incomplete bladder emptying symptoms along with nocturia).

Having completed this aspect of the history, attention should be turned to the middle compartment checking for symptoms of dyspareunia, vulvodynia and asking questions regarding previous gynaecological surgery including previous repairs and their nature and type and whether or not they have had a hysterectomy. Pelvic pain, including unilateral or bilateral groin discomfort and sacral backache are frequently present.

Finally, attention can be turned to the posterior compartment elucidating symptoms of constipation, irritable bowel like syndromes, passive and stress faecal incontinence, obstructed defecation, haemorrhoids and anal fissures, again including any history of previous surgery attempting to correct the symptoms.

Examination again, involves a tri-compartmental assessment. Firstly anteriorly, of the urethra and its surrounding tissues, and the bladder for cystocoele. In the vagina a speculum examination is needed to look at the cervix for apical descent and enterocoele. Finally, examination of the posterior compartment includes digital rectal examination, sigmoidoscopy and determination of rectocoele, perineal descent and benign anal pathologies.

2. What approach should be taken for the findings from the assessment?

The above method of patient assessment, once it becomes an ingrained and natural process to the specialist will reveal reproducible, reliable and repeatable patterns of symptoms and examination findings. These are no coincidence. In fact, a patient presenting with an isolated symptom (other than stress urinary incontinence) in the absence of any other findings should raises suspicion as to causes outside of organ prolapse.

One particularly common symptom complex of obstructed defecation, urinary urgency, nocturia, pelvic pain and deep dyspareunia, has already been described by Petros and Ulmsten and given the name Posterior Fornix Syndrome.³ With increasing expertise clinicians will uncover further 'complexes' of their own, named or otherwise.

Almost always, these symptoms are associated with findings of organ prolapse at examination. However, it is well-recognised that some patients even with severe symptoms have minimal evidence of prolapse and these are often some of the most difficult patients in whom to advise management and treatment. So what do we treat? Symptoms or prolapse? In the majority of

So what do we treat? Symptoms or prolapse? In the majority of cases unless the degree of prolapse has reached grade 2 to 3 where it is visible or palpable at the introitus, most patients are unaware of lesser degrees of descent. In the absence of symptoms these patients do not require treatment. If there are no symptoms, treatment of these incidental findings will provide no clinical improvement but places the patient at risk of unnecessary complications which should therefore be avoided.

For patients with significant symptoms the options are conservative or surgical. Conservative measures include pelvic floor physiotherapy, behavioural training, nutritional advice, and pharmacological agents. A critical look at these approaches will show that each aspect of the advice is aimed at a single symptom but may not serve to improve the global problem. Drinking less water in combination with anticholinergics to the point of dehydration may help with over active bladder and nocturia but only serve to worsen any obstructed defecation. The use of laxatives and stool softeners may help constipation and obstructed defecation but may serve to worsen any coexistent faecal incontinence.

It is more than likely therefore that conservative measures can be aimed at a single salient symptom in the absence of more prominent associated symptoms. Where the symptoms are severe and multiple, conservative management, especially when compartmentalised is unlikely to provide the patient with the improvement that they seek.

3. How should it be investigated?

For the most part a comprehensive history and examination will tell the clinician almost everything that is required to advise management. However, at times there will be difficulties in correlating examination findings to the history and there may be conflicting information provided by both the history and examination together. In order to confirm suspicions, clinicians may rely on further investigations such as ultrasound and proctography to image the functional behaviour of the various compartments in question, in order to make a definitive diagnosis. Anorectal manometry and urodynamics are more likely to find a place as research tools than to guide individual patient management.

It must also not be forgotten that many patients will have foregone their normal screening procedures and before any attempt is made to approach symptoms from a functional perspective organic pathology must be excluded. This may require cystoscopy, colposcopy/smear, or colonoscopy along with appropriate imaging using Ultrasound, CT or MRI where indicated. Need for these investigations is reliant upon the expertise of the involved clinician.

4. What surgical approaches are available and on what paradigms are they based?

It is difficult to argue against the logic that the surgical approach to the patients' symptoms and associated prolapse, should where possible be based on a theory that determines causation based on natural physiological function, relates symptoms to anatomical abnormalities that guide surgical repair and aims to restore the anatomy as close as possible to its congenital origins. At present the only theory that satisfies the criteria listed above is the Integral Theory originally proposed by Petros and Ulmsten.⁴ The theory is based on the hypothesis that weakened ligaments that support the female pelvic organs are responsible for the symptoms, namely, the pubourethral ligament, the cardinal ligament, the uterosacral ligament and the deep transverse perineal ligament/body. It is suggested in this theory that direct repair of these ligaments using reinforcing tapes tensioned appropriately within the native ligament will restore the anatomy, restore function and improve symptoms. The theory relates different ligaments and combinations of ligaments to different symptoms and combinations of symptoms in a reliable and reproducible manner. Current evidence appears to support that this approach has the greatest impact on global symptoms of all the operations that are currently proposed.

Even the gold standard laparoscopic mesh ventral rectopexy performed by colorectal surgeons only addresses the posterior compartment symptoms. Abdominal sacrocolpopexy is often nonanatomical and is aimed more at prolapse than symptoms. Frequently hysterectomy is advised but there appears to be no solid evidence or concept to support this.

The Tissue Fixation System of surgical repair, based on the Integral Theory, provides a more long-term support compared to the native tissue repair and due to the use of mesh tapes rather than mesh sheets uses the absolute minimum of prosthesis required to provide the necessary support. In fact only 3 to 4 cm of each tape is in direct contact with vaginal tissue per se, the remainder being contained within the ligament. It also facilitates the natural physiological movement of the rectum and bladder around the vagina. The tape is only 7mm in width, non-stretch and the anchors provide a tensioning system which allow it to be tensioned to the individual needs of each patient. The system itself is minimally invasive, highly precise and anatomical. It aims to address all of the symptoms at the same procedure.

Doubtless, any reader who is aware of another operation that also satisfies these criteria that has not been mentioned in this Commentary will write to the Journal.

5. Who should be performing the surgery?

A multi-compartmental surgical approach to pelvic organ prolapse and associated symptoms requires an understanding of the surgical anatomy of all three compartments, something that is not currently taught by the individual disciplines. A global approach to pelvic organ prolapse especially that based on the Integral Theory necessitates specific training requirements and fellowships at a senior level of training, tailored accordingly. At present these are simply not available and it is requisite upon any specialist to try and obtain this training after their substantive appointment. This is difficult, time consuming and expensive. Many may wish not to do this and to continue to perform the more standard surgery taught as part of current postgraduate training.

We can no longer follow the old adage of "see one, do one, teach one." Surgeons must be as rigorously approved to use a prosthetic product, as the product was to gain license and registration in the first place. One without the other does not protect the patient.

In my opinion, to move forward, first we must go backwards. We must disassemble the current multi-compartmental approach of urology, gynaecology and colorectal surgery. We must start again. We must use the knowledge we have for revolution not further evolution. Comprehensive training in all aspects of pelvic dysfunction should be the standard. Functional pelvic medicine may separate from oncological and other aspects within the disciplines. The pressure to do this must come from trainees. It will not come from the Colleges. After all, they exist to serve their own compartment. We must challenge the idea that one compartment is king. The King is dead. Long live the Pelviperineologist!

REFERENCES

- I. Manning J, Korda A, Benness C, Solomon M. The association of obstructive defecation, lower urinary tract dysfunction and the benign joint hypermobility syndrome: a case-control study. Int Urogynecol J Pelvic Floor Dysfunct. 2003; 14: 128-32. Epub 2003 Mar 12.
- Manning J, Eyers AA, Korda A, Benness C, Solomon MJ. Is there an association between fecal incontinence and lower urinary dysfunction? Dis Colon Rectum. 2001; 44: 790-8.
- Petros PE, Ulmsten U. The posterior fornix syndrome: a multiple symptom complex of pelvic pain and abnormal urinary symptoms deriving from laxity in the posterior fornix. Scand J Urol Nephrol 1993; 27 (Suppl 153) part IV: 89-93.
- Petros PE, Ulmsten UI. An integral theory of female urinary incontinence. Experimental and clinical considerations. Acta Obstet Gynecol Scand Suppl. 1990; 153: 7-31.

Dr Darren M Gold MSc, FRACS, FRCS(Gen), FRCS(Eng), MBBS Senior Lecturer in Surgery, St Vincent's Clinical School, UNSW (Australia) dandjgold@gmail.com

Post vesico-vaginal fistula repair incontinence - A new hypothesis and classification potentially guide prevention and cure

PETER PETROS³, GORDON WILLIAMS², ANDREW BROWNING¹

¹ Arusha Tanzania, Fistula Dept

² Bethel Teaching and General Hospitals Addis Ababa Ethiopia, Urology

³ St Vincent's Hospital Clinical School, University of NSW, Sydney, Professorial Unit, Department of Surgery

Background: Post-repair urinary incontinence is a major problem in women who have had successful repair of their vesico-vaginal fistula. Rates of incontinence of 16% to 55% after successful repair of the fistula have been reported. The basis of our hypothesis is the demonstration in the normal patient that 3 oppositely acting directional vectors close the distal and proximal parts of urethra. Adequate elasticity is required in the bladder neck area of the vagina for these two mechanisms to operate independently. *The hypothesis* Tissue necrosis and consequent scarring in the bladder neck area of the vagina "tether" the stronger posterior vectors to the weaker forward vectors, overcoming them, so that the urethra is opened out instead of being closed. *Testing the hypothesis* The treatment proposed during the primary fistula repair is to release the vaginal tissue from its scarred attachments to the urethra and pubic bones. After repair of the bladder defect, if there is a gap between the dissected walls of vagina (i.e., a tissue deficit), a skin graft is inserted to restore the elasticity required in the bladder neck area of the vaginas to operate independently of each other. Similar principles apply to patients with ongoing incontinence some time after fistula closure. *A new classification* We believe that there is only one issue as regards fistula classification. If, after full dissection of the vagina off the pubic bones and urethra the two sides of vagina remain separated, then a skin-on flap is required. Any forcible approximation of tissue will lead to problems.

Keywords: Post fistula repair incontinence; Fistula; Tethered vagina; Skin-on Martius graft; Singapore graft.

INTRODUCTION

It is estimated that at least 3 million women in poor countries have unrepaired vesicovaginal fistulas, and that 30 000–130 000 new cases develop each year in Africa alone.¹ The psychosocial damage is devastating, with many of these women divorced, alienated and exiled from their families.¹

Success rates of closure for primary procedures between 73% and 90% have been reported by throughout Africa.² The FIGO training manual aims to have at least 85-90% closure rate. These impressive results have unmasked another major problem: persistent urinary incontinence even after successful closure of the fistula. Rates of incontinence of 16% to 55% after successful repair of the fistula have been reported.² For many women, after a repair of the vesicovaginal fistula, urethral incontinence is so severe that their incontinent symptoms remain unchanged. These women subsequently believe their successful repair was a failure. Urodynamics (UDS) based therapy does not appear to be successful. On UDS testing at the Addis Ababa Fistula Hospital (AAFH), 121 women had a mixture of stress and detrusor instability (DI), 18 pure stress and 2 DI only. 29 had overflow and 6 were normal. Treatment with 2 months Oxybutynin in 155 women with DI cured only 9 and improved 65 (GW, AAFH unpublished data). Nor have attempts at surgical cure been overly successful. A "patient dry" rate of 24% was recently reported in 96 patients undergoing a fascia lata sling.²

THE HYPOTHESIS

The hypothesis had its origins in a visit to AAFH by one of the authors (PP) in 2012 where many patients were found to have some, but not all characteristics of the Tethered Vagina Syndrome.³ One major point of difference was that urine leakage at night is extremely rare in women who have the Tethered Vagina Syndrome, but not uncommon in the post-repair fistula patient. The hypothesis and suggested treatment follows many discussions between the authors since that date.

In previous studies, it was assumed that the cause of post-fistula incontinence was either urinary stress incontinence (USI) or an unstable bladder.^{2,4} Though urine loss may be lost with effort with both USI and Tethered Vagina, the pathogenesis of Tethered Vagina Syndrome is quite different from that of urinary stress incontinence (USI). Whereas USI is usually caused by urethral hypermobility, a result of a loose pubourethral ligament, Tethered Vagina Syndrome is caused by loss of elasticity in the bladder neck area of vagina, figs 1A,1B and 2. In the Western woman, this is a result of excess bladder neck elevation after a Burch Colposuspension or scarring after vaginal repair.³ Treatment is by a plastic operation to augment vaginal tissue in the bladder neck area of vagina, or if there is significant tissue deficit, a skin graft is applied, preferably a skinon Martius graft,⁵ figure 3, Singapore graft or a split labium minus graft.6

It is our hypothesis that a major cause of post fistula repair incontinence is neither a loose pubourethral ligament nor an overactive bladder. Rather, it is tissue necrosis consequent upon obstructed labour which leads to scarring in the bladder neck area of the vagina. This "tethers" the stronger posterior vectors to the weaker forward vectors, figure 2, overcoming them, so that the urethra is opened out instead of being closed on effort and in severe cases, at rest.

In the normal continent patient, figures 1A, 1B, PCM vector (m.pubococcygeus) stretches the distal vagina forwards against the pubourethral ligament (PUL) to close the distal urethra.⁷ The backward/downward vectors, levator plate (LP) and conjoint longitudinal muscle of the anus (LMA) stretch and rotate the proximal urethra backwards and downwards around PUL to close the bladder neck.⁷ Adequate elasticity in the bladder neck area of vagina ("zone of critical elasticity" (ZCE), fig1A,1B) is required for this to occur.⁷

With significant scarring at ZCE, the vector forces (backward arrows, figure 2) are directly transmitted via the scar to overcome the weaker forward vector PCM. In consequence, the posterior urethral wall is forcibly pulled open, resulting in a sudden rush of urine typically on straining or getting up off a chair. With coughing there may be little or

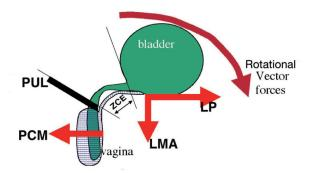

Figure 1A. – Normal urethral closure in the female during coughing or straining⁶ PCM = m.pubococcygeus. LP= levator plate ;LMA= conjoint longitudinal muscle of the anus; PUL=pubourethral ligament. ZCE (zone of critical elasticity), allows separate action of forward and backward vectors.

no urine loss, as there may be just sufficient elasticity for the rapid opposite motion of the fast twitch fibres. This explains why post VVF incontinence patients often leak when downward pressure is exerted with a speculum in the vagina. This action removes any remaining elasticity in ZCE. In women such as many of those from AAFH who wet constantly, the tethering effect may be sufficiently severe as to keep the urethra in a constantly 'open' position even at rest, so leakage is continuous.

OBJECTIVE FINDINGS CONSISTENT WITH THE HYPOTHESIS

The only objective anatomical study of which we are aware is the 4D ultrasound study performed by Dietz et al.⁴ Dietz mentioned scarring throughout the study "assessment was often difficult due to extensive scarring, a common feature after VVF (vesicovaginal fistula)". However, Dietz et al did not quantify the amount and incidence of scarring, as their objectives were to determine the effects on muscle function. The finding of extensive scarring supports our hypothesis.

Though 52/95 women were said to have symptoms of urinary stress incontinence (USI), only 3 had hypermobility on ultrasound examination), of whom 2 had a positive

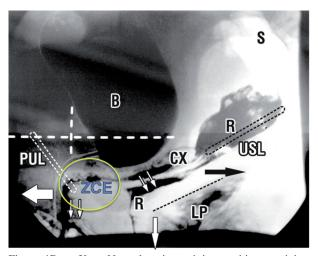

Figure 1B. – Xray Normal patient, sitting position, straining. Oppositely acting vector forces during straining (arrows) indicates the imperative of an elastic zone at ZCE so as to allow the vector closure forces to operate independently. Labelling as in 1A. CX = cervix; R = rectum; B = bladder; USL = uterosacral ligaments; S = sacrum.

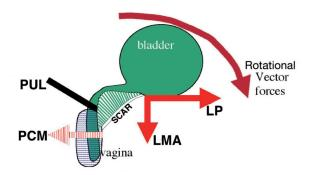

Figure 2. – Mechanism of scar induced incontinence During effort, LP/LMA vectors overcome the weaker PCM vector (weakness indicated by broken lines) to open out the urethra as per micturition.⁶

clinical stress test, urine loss not being through the urethra.⁴ If a loose pubourethral ligament (hypermobility) was a major cause of post incontinence surgery urine loss, there would have been a far greater number with hypermobility than the 2/95 recorded.

Abnormal levator function and anatomy in women patients with vesicovaginal fistula was found.⁴ Levator avulsion was 28% (unilateral) and 11% (bilateral), no more than in unselected urogynecological patients in the developed world. There was no evidence of permanent denervation of the levator ani, nor was there any muscle weakness detected on palpation of the puborectalis muscles.⁴ The finding of normal muscle strength is consistent with our hypothesis of an external factor, scarring, disturbing the urethral closure function.

Proposed surgical methodology for prevention and treatment of post-incontinence surgery incontinence

Because of tissue necrosis and destruction, scarring and deficit of the tissues is generally present. The dissection techniques applied for cure of VVF generally involve the mobilization of neighbouring tissues. Although it is taught that the tissues be closed with no tension, often the vaginal defect is stretched to cover the tissue deficit. Unfortunately such tissues are subject to viscoelastic creep and tend to migrate back whence they came. A new gap is created below the epithelium and scarring occurs with secondary intention creating the conditions for scar-induced incontinence.

PREVENTION

It is our belief that the focus of treatment for post-fistula incontinence should, above all, be on prevention: ensuring that there is adequate elasticity in the bladder neck area of the vagina during the primary fistula repair.

In this endeavor, only a single principle should be observed: if, after dissection, there is a natural gap between the two walls of vagina, the tissues should not be forcibly closed. Rather, a skin graft should be applied to cover the gap. Ideally, the graft should come with its own blood supply .^{5,6} A skin-on Martius graft (or similar, e.g. Singapore graft), fig3, needs to be applied to the bladder neck area of the vagina (ZCE), as this is the only way to restore the elasticity required in this area for independent function of the opposite vector forces.

Because of language and infrastructure issues, there will be problems in performing a systematic objective study using validated questionnaires, pad tests, adequate post-operative review.

A simple test, dryness or not, may possibly be sufficient assessment.

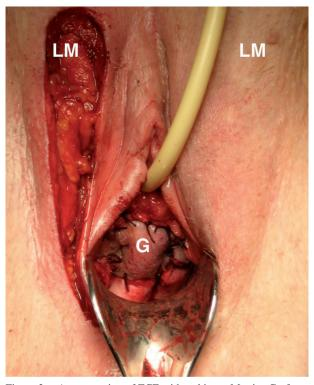

Figure 3. – Augmentation of ZCE with a skin-on Martius Graft restores independent movement of the vector forces. LM=labium majus; G=graft sutured to bladder neck area of vagina to cover the tissue deficit.

Though we have successfully tested the hypothesis in a small handful of patients with promising initial results, further testing is required.

A NEW CLASSIFICATION

A classification has to be useful as a predictor and guide to treatment. As we see it, the whole issue of post-fistula incontinence is essentially a biomechanical problem deriving from vaginal tissue deficit and scarring.

In this context, we believe that there is only one issue as regards classification. If, after full dissection of the vagina off the pubic bones and urethra the two sides of vagina remain separated, then a skin-on flap is required. Any forcible approximation of tissue will lead to problems.

Separate to this is the status of the organ, bladder, urethra, ureters, rectum. A classification is not required here. Any repair has to mimic the anatomy. If a urethra is destroyed, a smooth muscle tube has to be fashioned which connects with the detrusor; a pubourethral ligament-like structure has to be fashioned at midurethra to prevent urinary stress incontinence and a layer of skin fashioned below the urethra to re-constitute a suburethral vaginal hammock.

A skin-on Martius graft or similar can augment vaginal tissue in cases of rectal damage.

If after the anatomy has been restored a patient complains of urgency, pain, nocturia, these symptoms are dealt with according to the protocols of the treating surgeon.

CONCLUSIONS

We have proposed a new direction for prevention and cure of post vesicovaginal fistula incontinence. The methodologies proposed are biomechanically based and are simple to perform. However, they await a properly planned RCT, performing the graft or not, dryness or not, in a well co-ordinated series of patients. Short term results would be available. Longer term results may be logistically difficult to assess.

POSTSCRIPT 1. Dr Andrew Browning inserted skin grafts on 5 patients cured of fistula but still leaking urine. Mean pre-op one hour pad loss was 184ml; post-op loss was 22ml in one patient and 4 were completely dry. The study is proceeding.

POSTSCRIPT 2. Cure of massive urine loss with a skin graft we see as the ultimate test of the Integral Theory.

CONFLICTS, FUNDING None.

rtone.

CONTRIBUTIONS

Other than the diagrams, all authors contributed equally, hypothesis, writing, revision.

REFERENCES

- Wall LL Obstetric vesicovaginal fistula as an international public-health problem Lancet 2006; 368: 1201-09.
- Ascher-Walsh CJ Capes TL Lo Y Idrissa A Wilkinson J Echols K Crawford B Genadry R, Sling procedures after repair of obstetric vesicovaginal fistula in Niamey, Niger, Int Urogynecol J. 2010; 21: 1385-1390.
- Petros PE & Ulmsten U. The free graft procedure for cure of the tethered vagina syndrome. Scandinavian Journal of Urology and Nephrology, 1993: 27 Supp. 153: 85-87.
- Dietz HP Tekle H, Williams G Pelvic Floor Structure and Function in Women with Vesicovaginal Fistula J Urol. 2012; 188: 1772-1777.
- Goeschen K, Müller-Funogea A, Petros P. Tethered vagina syndrome: cure of severe involuntary urinary loss by skin graft to the bladder neck area of vagina. Pelviperineology 2010; 29: 100-102.
- Petros PE. The split labium minus flap graft technique. Int J Urogyn. 2004; 15: 95-98.
- Petros PE & Ulmsten U. An Integral Theory and its Method, for the Diagnosis and Management of female urinary incontinence. Scand. J. Urol. Nephrol. 1993: 27 Supp. 153-1-93.

Correspondence to: Peter Petros E-mail: pp@kvinno.com

The spectrum of anorectal malformations: a congenital disease for the general surgeons

PAOLA MIDRIO

Pediatric Surgery, Ospedale Ca' Foncello, Treviso, Italy

To be born with an anorectal malformation (ARM) is a rare event, estimated on 1 every 3000 live births. Many progresses have been made since the first reports by Paulus Aegineta,¹ but unfortunately two aspects are still unknow, or little known, that is the causes of this complex malformations and the ability to predict all possible associated malformations.

As for the esophagus, also the final part of the intestine, and in particular the anus, is little visible during pregnancy and, certainly, not at an early stage. Therefore the diagnosis of any sort of anorectal malformations is still at birth with obvious psychological impact on the neo-parents. The percentage of associated anomalies can be as high as 50% of cases, affecting, with different combination, the urologic tract, vertebral spine and spinal cord, heart and gastrointestinal system.² More systems are involved, more complex is the surgical repair, and more compromised can be, ultimately, the quality of life in the long term. Therefore, this kind of patients, throughout their entire life, will likely need different specialists to take care, time by time, of different problems. Pediatric surgeons and stoma therapist initially and until completion of surgical steps, pediatric urologists, neurosurgeon, orthopedist, social worker and/or psychologist at time of school, and gynecologist, urologist, colorectal surgeon and, again, psychologist since adolescence on. Besides medical and paramedical figures, the associations of affected patients or associations of patients sharing common problems, such as stomas and incontinence, are nowadays present throughout the world with the aim to help each other by collecting and sharing similar experiences and by providing neutral advices on the best centers of care.

A patient born in the last four or five decades with an ARM, either isolated or associated to other malformations, is expected to be alive nowadays and to face some of the problems listed above. The transition from pediatric to adult care for these patients is still largely inadequate almost around the world. Colorectal surgeons, urologist and gynecologists may be not prepared to be involved in the care of these patients who, conversely, may be reluctant to address any pediatric specialists. It is time, as for other mal-

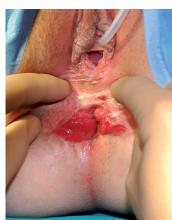

Figure 1. – Extensive ectropion of the anal mucosa.

formations, pediatric and adult specialists get together thru workshops, websites and practice to guarantee an adequate level of competence to these patients. Such patients, indeed, may present a wide spectrum of complications which are relatively common conditions for pediatric surgeons, but are rarely seen by adult providers and a multidisciplinary approach is highly recommended for these complex cases.

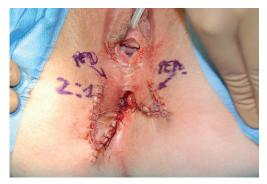

Figure 2. - Final aspect with mobilization of two V-Y flaps.

An example of such successful cooperation is herein reported. Sara was born 25 years ago with a recto-vestibular fistula, esophageal atresia, cardiac defects and asymmetric arms. At birth she underwent the esophageal repair and an "anorectoplasty", which consisted in the suture of the posterior wall of the rectum to the perineum, leaving the anterior wall ending into the vestibulum. At 3 years of age a formal anorectoplasty was performed under the protection of a colostomy and subsequently closed. She was followed by pediatric surgeons for a couple of years and then lost at follow up. At adulthood age she visited a colorectal surgeon because of fecal incontinence and an extensive ectropion of anal mucosa that limited her physical activity, attendance at work, and private life (Figure 1). The colorectal surgeon referred the patient to the pediatric surgeons of the center that treated her during childhood and together they examined her under sedation. At inspection the anus was patent, placed in the center of the sphincters, and an extensive portion of anal mucosa, inflamed and bleeding, extruded. Upon suggestion of the general surgeon, a plastic surgeon was consulted and a team composed by plastic and pediatric surgeons performed an anoplasty with resection of the prolapsed mucosa and mobilization of two V-Y flaps (Figure 2). The flaps healed very well and she could start using a mechanical system to empty the rectum, in order to control the fecal incontinence, and she is currently attending regular shifts at work.

The follow-up of anorectal malformations is life long and it may interest many specialists of adult care even if the malformations are treated during the first months of life by pediatric surgeons.

REFERENCES

- Paulus A: On the imperforate anus. In The Seven books, book VI, section LXXXI; translated by Adams F for the Sydenham Society, London 1944.
- Alexander Matthias Holschneider and John M. Hutson. Anorectal Malformations in Children: Embriology, Diagnosis, Surgical Treatment, Follow-up. 2006 Ed.

Correspondence to:

Paola Midrio, M.D.

Ospedale Ca' Foncello, P.le Ospedale 1, I-31100 Treviso E-mail: pmidrio@ulss.tv.it

Vaginal evisceration in a patient with post hysterectomy vault prolapse managed conservatively with a vaginal ring pessary

ANDREAS CHRYSOSTOMOU

University of Witwatersrand, Obstetrics and Gynaecology

Abstract: Vaginal evisceration (VE) is a rare but potentially morbid gynaecological complication with less than 120 cases1 reported in the literature. We present a case of VE in an elderly woman with a post hysterectomy vault prolapse managed conservatively with a ring pessary.

Key words: Vault prolapse; Vaginal evisceration; Vaginal ring pessary.

CASE REPORT

The patient was a 65-year-old postmenopausal Caucasian female with two previous vaginal deliveries. She was obese with a body mass index of 28,5. Her surgical history included a Total Abdominal Hysterectomy and Bilateral Salpingoophorectomy in 2001. In November 2002 and May 2006, she had vaginal repairs of recurrent vaginal vault prolapse with native tissue.

In January 2010, the prolapse recurred once again, and she was not keen to have any further surgery. A vaginal ring pessary was inserted which controlled the prolapse until the morning of 2 December 2011 - when she removed the pessary to clean it, she noticed the small bowel protruding from the vagina.

The patient was brought into casualty immediately where approximately 30-40 cm of small bowel was confirmed to be protruding through the vaginal vault and out of the introitus. Clinically the bowel appeared viable and she was immediately taken for Laparotomy, at which time the bowel was pulled back through the vaginal vault (which had ruptured presumably due to pressure from the pessary). The bowel was assessed by a specialist surgeon, who declared it viable, thus it was left in situ.

The vaginal vault edges were excised and the vault was closed. An Abdominal Sacrocolpopexy, using prolene mesh, was performed. The post-operative course was uneventful and she was discharged from the hospital on 6 December 2011. There have been no further complaints during the follow-up.

DISCUSSION

Vaginal cuff dehiscence with intestinal evisceration is a very rare gynaecological complication that occurs in posthysterectomy women. It is a surgical emergency necessitating resuscitation and prompt surgical intervention. The incidence varies from 0,24-0,31%.¹⁴ Higher incidences of up to 4,9% are reported to be following Laparoscopic Hysterectomy, especially if the cuff closure is done Laparoscopically, as compared to 0,29% following Vaginal Hysterectomy and 0,12% following Total Abdominal Hysterectomy.²

Early recognition and prompt intervention was vital for this case. Any delay in diagnosis and intervention has the potential to lead to significant morbidity and mortality. Important steps to manage this condition are the reduction of the eviscerated vaginal content, assessment of the intestinal viability and excision of the necrotic vaginal tissue, with repair of the vaginal defect.

Abdominal Sacrocolpopexy with synthetic mesh (prolene) to treat the vault prolapse was chosen for this case. The use of synthetic mesh to prevent recurrent vault prolapse at the time of VE repair is supported by the literature.⁵

Ring pessaries have been used for treatment of pelvic organ prolapse, as in this case, successfully for centuries. Over the years, complications have been described: bleeding, vaginal discharge, extrusion of the device, pain, constipation and incontinence.

In conclusion, this is the first reported case where the ring pessary lead to rupture/dehiscence of the vaginal cuff and consequent evisceration of the small intestine into and outside of the vagina. The medical practitioner should consider this complication in his/her patients with pelvic organ prolapse managed with ring pessaries, as any delay in recognising this complication may lead to devastating consequences.

REFERENCES

- 1. 1 Gandhi P, Jha S. Vaginal vault evisceration. The Obstetrician and Gynaecologist 2011; 13:231-37.
- Hur HC, Guido RS, Mansuria SM, et al. Incidence and patient characteristics of vaginal cuff closure dehiscence after different modes of hysterectomies. J Minim Invasive Gynecol 2007; 14:311.
- Iaco PD, Ceccaroni M, Alboni C, et al. Transvaginal evisceration after hysterectomy: is vaginal cuff closure associated with a reduced risk? Eur J Obstet Gynecol Reprod Biol 2006; 125:134.
- Croak AJ, Gebhart JB, Klingele CJ, et al. Characteristics of patients with vaginal rupture and evisceration. Obstet Gynecol 2004; 103:572.
- Jurus D, Finamore P, Vakili B. Use of synthetic mesh to prevent recurrent vaginal evisceration: a case report. Int Urogynecol J 20:259-60.

Correspondence to:

Dr A Chrysostomou

Tel: +27 83 324 4122 - PO BOX 29699

Sandringham 2131, Johannesburg, RSA Email: andreas.chrysostomou@wits.ac.za

MR imaging of vaginal morphology, paravaginal attachments and ligaments. Normal features

VITTORIO PILONI

Iniziativa Medica, Diagnostic Imaging Centre, Monselice (Padova), Italy

Abstract: Aim: To define the MR appearance of the intact vaginal and paravaginal anatomy. *Method:* the pelvic MR examinations achieved with external coil of 25 nulliparous women (group A), mean age 31.3 range 28-35 years without pelvic floor dysfunctions, were compared with those of 8 women who had cesarean delivery (group B), mean age 34.1 range 31-40 years, for evidence of (a) vaginal morphology, length and axis inclination; (b) perineal body's position with respect to the hymen plane; and (c) visibility of paravaginal attachments and ligaments. *Results:* in both groups, axial MR images showed that the upper vagina had an horizontal, linear shape in over 91%; the middle vagina an H-shape or W-shape in 74% and 26%, respectively; and the lower vagina a U-shape in 82% of cases. Vaginal length, axis inclination and distance of perineal body to the hymen were not significantly different between the two groups (mean \pm SD 77.3 \pm 3.2 mm vs 74.3 \pm 5.2 mm; 70.1 \pm 4.8 degrees vs 74.04 \pm 1.6 degrees; and \pm 3.2 \pm 2.4 mm vs \pm 2.4 \pm 1.8 mm, in group A and B, respectively, *P* > 0.05). Overall, the lower third vaginal morphology was the less easily identifiable structure (visibility score, 2); the uterosacral ligaments and the paraurethral ligaments were the most frequently depicted attachments (visibility score, 3 and 4, respectively); the distance of up to 40% in the depiction of uterosacral, cardinal and round ligaments occurred in both groups. *Conclusions:* nulliparous women and women after cesarean and elivery do not differ significantly in their vaginal and paravaginal anatomy. Although MR mapping seems a promising tool, failure to depict any support structure in singular cases cannot be considered evidence of abnormality.

Keywords: Female pelvic MRI; Vaginal and paravaginal MR anatomy; Endopelvic fascia; MR imaging of normal parametrium and paracolpium.

INTRODUCTION

MR imaging, the newest technique used to evaluate pelvic floor anatomy, can provide detailed visualization of minute structures and could be helpful in the evaluation of the vaginal and paravaginal supporting anatomy, both of which are potentially involved in determining pelvic organ prolapse (POP). Compared with the more traditional techniques such as fluoroscopy and ultrasonography, MRI has several advantages including lack of ionizing radiation and superior contrast resolution of soft tissues. Unfortunately, to our knowledge little attention has been given in the literature to the issue of the MR imaging of vaginal and paravaginal anatomy as it appears in women before vaginal delivery. In addition, it seems likely that the vagina itself largely varies in shape in the healthy population. The aim of the present paper was to revitalize interest in this issue and highlight the role of MRI for proper identification of vaginal and paravaginal anatomy. With this purpose, MR series obtained in a group of nulliparous women with no evidence of pelvic organ prolapse were compared with those of a group of women who received cesarean section at delivery.

MATERIALS AND METHODS

Between January 10 and December 30, 2014 we reviewed the MR series of pelvic examinations performed at the diagnostic Imaging Centre of the Iniziativa Medica institute, Monselice (Padua), Italy in 25 nulliparous women aged 28-35 years, mean 31.3 years (group A) and in 8 women aged 31-40 years, mean 34.1 years (group B) who had had at least one cesarean delivery. Clues for the examination included characterization of known or suspected benign pathology such as uterine fibroid, ovarian cyst and search for endometriosic foci. Before the examination, the subjects answered a set of standardized questions on their history of urinary symptoms, bowel habit, and sexual activity, if any. Subjects with symptoms/signs of pelvic organ prolapse at physical examination, evacuation dysfunctions or lower urinary tract (LUT) symptoms, and those with history of prior pelvic surgery were excluded. Patients were imaged with a 1.5 T superconductive, horizontally oriented, magnet system (Philips Medical System, Achieva model, The Netherlands) equipped with high-speed gradients and a surface phased-array coil (Body SENSE XL Torso) wrapped around their pelvis. The typical examination was usually conducted on the following lines: T2-weighted images were obtained in all three planes (sagittal, axial and coronal) to provide a complete evaluation of pelvic floor anatomy using fast recovery spin echo pulse sequence (TR/TE, 3704/90 ms; FA, 90°; FOV, 320 cm; BW, 253.0; slice thickness, 4 mm; interslice gap, 1 mm; matrix size, 444 x 310; ETL, 18 and four excitations; scan time, 2.24 min). When needed, for better depiction of paravaginal anatomy, ligaments and levator ani muscle attachments, a proton density (PD) and a short tau inversion recovery (STIR) pulse sequences were also obtained in the axial and coronal plane. Occasionally, using specially adjusted oblique planes was also found useful. A single radiologist (P.V.) used a standardized approach for image analysis which followed the basic principles described by Tunn, Chou and coworkers.1-3 With regard to the terminology, the vaginal canal was used to denote the fibromuscular conduit that extends from the vulva to the the cervix of the deep uterus at approximately a 90 degree angle and about 60 degrees to the horizontal; the term vaginal wall included the vaginal mucosa, submucosa, and muscularis; and the term endopelvic fascia indicated those tissues between the vaginal muscularis and adjacent organs or the pelvic side walls.⁴ Special attention was given to visibility, signal intensity, and identification of vaginal wall structure and morphology at the De Lancey level I, II, and III.5 In addition, the MR features of fascial condensations in the expected sites including the perineal membrane, uterosacral, cardinal and round ligaments, paraurethral ligaments, as well as the attachments of levator ani muscle to the inside of lateral vaginal wall and to the internal obturator muscle were noted. Also, based on the symphysis pubis as anatomic landmark, the hymen plane was identified on sagittal MR images by drawing a line from the most posterior inferior point of the pubic bone through the external urethral orifice and the external vaginal opening (Figure 1). As such, with

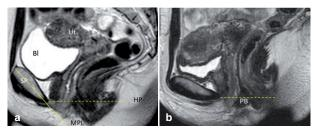

Figure 1. – (a): Method for tracing the hymen plane on T2-weighted TSE midsagittal MR images of female pelvis (a): a line is drawn (*dotted line*) starting at the lowermost posterior point of the pubic bone through the external urethral and vaginal orifices. The midpubic line (*continuous line*) is depicted for comparison. (b): The hymen plane is used as reference to measure the position of the perineal body and the distal vaginal angle. BL= bladder; UT= uterus; SP= Symphysis Pubis; MPL= midpubic line; HP= Hymen plane.

the plane of hymen being defined as zero, the location of the perineal body, expressed as millimeters above (negative numbers) or below (positive numbers) the hymen, was calculated. Moreover, the distal longitudinal vaginal axis relative to a horizontal reference line, referred to as the "distal vaginal angle" and the total vaginal length, defined as the greatest depth of the vagina,6 were measured. Finally, the MR anatomy appearance was characterized on individual pictures with regard to its (a) overall image quality, defined as the sharpness with which the single structure was depicted; (b) organ definition, defined as the ability to distinguish the various components as distinct anatomic structures; and (c) visibility score, defined as the frequency with which the presence (or absence) of the structure was visualized for each scanning level. To quantify them, a 4-point grading scale was used according to El Sayed7 when collecting data as follows: 1, not visible; 2, poorly visible; 3, moderately visible; 4, easily visible. Data analysis was performed with SPSS 5.1 (SPSS Inc, Chicago, III). Paired Student t tests were applied, with a significance level determined at P < 0.05 to assess the difference between group A and group B subjects. Values of various measurements were given as mean and standard deviation (SD).

RESULTS

The vaginal length varied from 68 to 84 mm and the mean was 77.3 mm (SD \pm 3.2 mm) in nulliparae; in comparison, the length varied from 71.4 to 86.03 mm with a mean of 74.3 mm (SD \pm 5.2 mm) in women after cesarean delivery, P > 0.05. The average distal vaginal angle was 70.1 degrees, range 58.2-77.4 degrees in nulliparous and 74.04 degrees, range 61.1-76.2 degrees in the cesarean group, P > 0.05. The average distance of the apex of the perineal body to the hymene plane was $+ 3.2 \pm 2.4$ mm, range -4 to +6 mm in nulliparous and $+ 2.4 \pm 1.8$ mm, range -1 to +7 mm in the cesarean group, P > 0.05.

Vaginal Morphology: at the DeLancey level I, the crosssectional vaginal configuration assumed a typical linear, horizontally oriented shape in over 91% of cases with a minimal (max 5°) obliquity toward the right or left side in the remaining 9% of cases. By contrast, a typical butterfly or H-shape of the vaginal morphology was seen in 74% and a W-shape in 26% of cases at the DeLancey level II showing a symmetric insertion to the inside of LA muscle and to the outer lateral margin of rectum (also called posterior vaginal sulcus), as opposed to a U-shape at the DeLancey level III in 82% of cases, respectively. Overall, the *enface* vaginal morphology was depicted at best in the midcoronal MR images as a rectangular structure of low signal intensity with thin bilateral, more or less symmetric linear

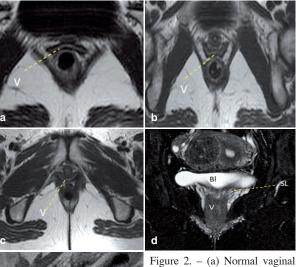

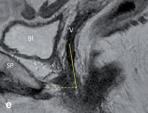

Figure 2. – (a) Normal vaginal morphology at MRI as seen on axial, coronal and sagittal planes: T2-weighted TSE axial images taken at DeLancey level I (a), Level II (b), and level III (c) for evidence of the three different vaginal shapes (*dotted line*); (d) coronal STIR midvagi-

nal image showing the vaginal apex and the site at which the suspensory vaginal support structures converge on both sides (dotted line); (e) sagittal T2 weighted TSE image showing the paracolpium as an hyperintense structure beyond the anterior and posterior vaginal walls. A vaginal angle of 72 degrees is formed by the intersection of the reference line (*dotted line*) with the distal vaginal axis (continuous line). V= vagina; BL= bladder; SL= suspensory ligaments; SP= symphysis publs.

stripes originating from its upper lateral corner, interpreted as the suspensory vaginal ligaments. On the other hand, the midsagittal MR images were ideal for determining vaginal axis inclination, total vaginal length, and perineal body's position with respect to the hymeneal plane (Figure 2).

Vaginal Walls: most commonly, on T2-weighted axial images the structure of the vagina had a two-layered, 2-3 mm thick consistent appearance showing homogeneous hypointense signal intensity which represented the combined anterior and posterior walls faced together with their virtual internal lumen showing a high-signal-intensity due to mucous or secretion in the center (see Figure 2 b). Occasionally, three vaginal wall layers could also be identified from internal to external as follows: a low-signal-intensity inner layer, an intermediate-signal-intensity middle layer, and a low-signal-intensity outer layer. These correspond to layers of squamous keratinized epithelium, lamina propria of loose connective tissue, and a muscular layer, respectively.8 T2-weighted sagittal images allowed easier depiction and interpretation of the vaginal wall lavers probably because of more favorable contrast and spatial resolution with adjacent structures.

Parametrium and paracolpium: the uterosacral and round ligaments were seen alternatively on axial and/or coronal MR images with a variable frequency of 71% and 58% of cases as thin linear structures of low signal intensity (Figure 3) extending from the upper part of the cervix to the sides of the sacrum, and from the angles of the uterus downward, laterally and forward through the inguinal canal to the labia majora, respectively. Despite their superior visibility rate (up to 79% of cases), the cardinal ligaments couldn't be recognized as isolated structures; rather, their identity was synonimus with the visible accompanying vas-

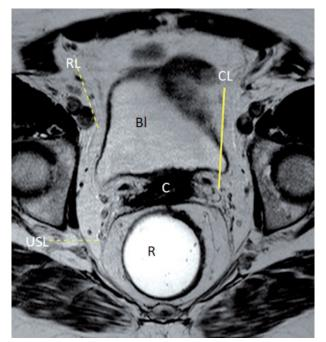

Figure 3. – Axial T2-weighted TSE image taken at the level of uterine cervix showing the supporting structures of the uterosacral ligaments as thin curvilinear hypointense stripes coursing backward (*short dotted line*) and a portion of the round ligaments (*long dotted line*) coursing forward; the site of the cardinal ligaments is inferred by the presence of vessels, limphatics and nerves (*long continuous line*). C= cervix; BL= bladder; R= rectum.

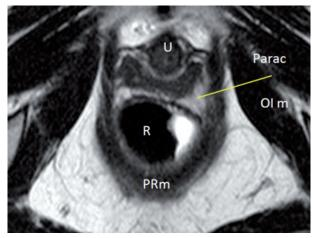

Figure 4. – The paracolpium on axial T2-weighted TSE image is depicted as an hyperintense structure surrounding the vaginal walls (*continuous line*). Parac= paracolpium; U= urethra; OIm= obturator internus muscle; PRm= puborectalis muscle; R= rectum.

cular supply, nerves and fat forming the parametrium. Overall, a failure rate of up to 40% in the depiction of the uterosacral and round ligaments at MR imaging was registered in both groups. The paracolpium was identified as a hyperintense structure surrounding the vaginal wall anteriorly, laterally and posteriorly with variable thickness. Its high signal intensity is considered a result of a combination of connective tissue and venous plexus which is bulkier around the upper third of the vagina (Figure 4).

Paraurethral attachments: three components were consistently recognized on axial MR images (Figure 5) in all but three cases, as follows: the periurethral ligaments as a thin hypointense arcuate structure coursing ventrally to the urethra and connecting the medial aspect of the puborectalis muscle of one side to the other; the paraurethral ligaments as a slightly oblique, hypointense thin structure originating

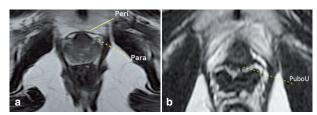

Figure 5. – (a) Paraurethral supporting structures seen on axial T2weighted TSE MR images: periurethral ligament (*continuous line*) and paraurethral ligament (*dotted line*); (b) pubourethral ligament (dotted line). Peri= periurethral ligaments; Para= paraurethral ligaments; PuboU= pubourethral ligaments.

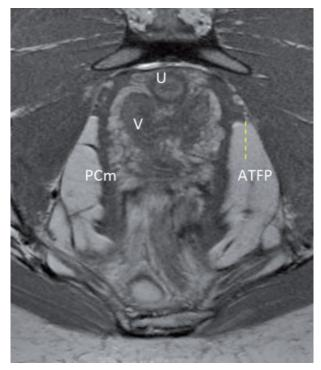

Figure 6. – Insertion of the pubococcygeus to the obturator internus muscle through the endopelvic fascia (*dotted line*) as seen on axial oblique proton density (PD) pulse sequence. ATFP= arcus tendineus fasciae pelvis; U= urethra; V= vagina; PCm= pubococcygeus muscle.

at the 4 and 8 o'clock position of the urethra and connecting its lateral wall to the periurethral ligament described above; and the pubourethral ligament, as a thin hypointense structure distinct from the anterior vaginal wall, located behind the posterior aspect of the urethra as an hammock which connects the urethra to the arcus tendineus fascia pelvis.

Levator ani muscle attachments: the insertion of iliococcygeus muscle to the inner border of the internal obturator muscle border, as seen on both T2-weighted axial and coronal images, served to localize the arcus tendineus fasciae pelvis while the insertion of the pubococcygeus muscle to the inside of the pubic bone and to the obturator internus muscle (Figure 6) testified the integrity of the pubocervical fascia.

Perineal membrane, perineal body and urogenital diaphragm: the perineal membrane is a primarily fibrous structure of intermediate signal intensity, triangular in shape spanning the space between the two ischiatic rami (Figure 7). It includes also a muscular component composed by the compressor urethrae and urethrovaginal sphincter. Superficial and inferior to the perineal membrane lies the perineal fascia made up of an adipose and membra-

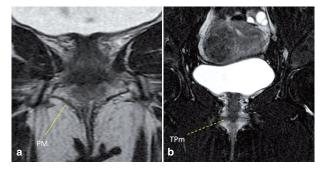

Figure 7. – (a) The perineal membrane is depicted on coronal T2weighted TSE images as a triangular shaped structure of intermediate signal intensity *(continuous line)*, uniting the ischiopubic rami of one side to the other. Figure (b) Corresponding STIR image (b) showing at best the superficial transverse muscle of perineus as a hypointense horizontal structure *(dotted line)*. PM= perineal membrane; TPm =trasversus perinei muscle.

nous layer providing the fatty tissue of the labia majora, and attached laterally to ischiopubic rami and posteriorly to the free margin of the urogenital diaphragm. Between its inferior fascia and the perineal fascia is the perineal space which contains the ischiocavernous and bulbospongiosus muscles and the perineal body. The latter appears as a pyramidal hypointense, fibromuscular structure lying in the midline of the perineum, posterior to the vagina and anterior to the anal canal (see Figure 1 b). It provides an anchor point for several muscles including the deep and superficial transverse perinei, the external anal sphincter, the pubovaginalis and sphincter urethrae and is depicted at best on both T2-weighted images taken in the sagittal and in the oblique axial plane (Figure 8).

A complete summary of the MR anatomic features and parameters observed in the patient population is presented on Table 1 and 2.

DISCUSSION

The term *vagina* is derived from Latin *vaginae*, literally "sheath". Anatomically, its precursor, called vaginal plate, derives from the growth of tissue that is located where the solid tips of the paramesonephric ducts (Müllerian ducts) enter the dorsal wall of the urogenital sinus as the Müllerian tubercle. Eventually, the central cells of the plate break down to form the vaginal lumen which is not fully canalized until sexual differentiation between males and females is completed. While the urogenital sinus persists as the vestibule of the vagina, two urogenital folds develop on the belly aspect of the genital tubercle giving rise to the labia minora, and to labioscrotal swellings which enlarge to form the labia majora.9 Progressively, the human vagina develops into an elastic fibromuscular canal resembling a deflated tube approximately 7.5 cm long across the anterior wall (front), and 9 cm across the posterior wall (rear), making the posterior fornix deeper than the anterior. While the anterior and posterior walls are touching each other, the lateral walls, especially in their middle area, are relatively more rigid; because of this, the vagina has an H-shaped cross section. From the lumen outwards, three layers are commonly described in the wall of the vagina, as follows: an internal layer consisting of a mucosa of non-keratinized stratified squamous epithelium with an underlying lamina propria of connective tissue forming folds which are more prominent in the caudal third of the vagina and appear as transverse ridges whose function is to provide the vagina with increased surface for extension and stretching; an in-

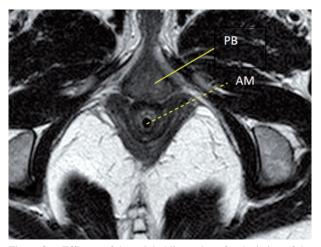

Figure 8. – Efficacy of the axial oblique plane for depiction of the perineal body *(continuous line)* as a distinct structure from the anal sphincter. The black dot *(dotted line)* indicates the intra-anal marker. PB= perineal body; AM= intra-anal marker.

TABLE 1. – Measurement of vaginal length, distal vaginal angle and perineal body position In nulliparous (Group A) and after cesarean delivery (Group B).

Parameter		Group A (n = 25)	Group B (n = 8)	$P^{\$\$}$
Age (yrs)	mean range	31.3 28-35	34.1 31-40	n.s.
Parity (n°)		0	1.2 (1-3)	
Vaginal length (mm)	mean range	77.3 (3.2) 68.2 - 84.5	74.3 (5.2) 71.4 - 86.03	n.s.
Vaginal Angle (°)	mean range	70.1 (4.8) 58.2 - 76.4	74.04 (1.68) 61.1 - 78.2	n.s.
Perineal Body				
position (mm)	mean range	+ 3.2 (2.4) -4 /+6	+2.4 (1.8) -1/+6	n.s. n.s.

§ - Relative to the hymeneal plane - (above) or + (below); S - P value .05; numbers in parenthesis are SD.

TABLE 2. – Visibility of vaginal and paravaginal anatomy at pelvic MRI in nulliparous and after cesarean delivery.

Observed structure		Scan plane				
	Overall	Organ	Visibility			
	Image quality	definition	score (€)			
Vaginal wall	4	4	4	Axial		
Vaginal shape						
Upper	4	4	4			
Middle	4	3	3	Axial		
Lower	2	2	2			
Vaginal Inclination	4	4	4	Sagittal		
Parametrium (ligmnt)						
Uterosacral	4	4	3	Axial		
Cardinal	3	2	2	Axial		
Round	3	3	2	Axial/Coronal		
Paracolpium	4	4	4	Axial/Sagittal		
Paraurethral (ligmnt)						
Periurethral	3	3	3			
Paraurethral	2	2	2	Axial		
Pubourethral	3	3	2			
Endopelvic Fascia (Insertion)						
Iliococcygeus m.	4	3	3	Axial/Coronal		
Obturator int. m.	4	3	3	Axial/Coronal		
Pubococcygeus m.	3	3	3	Axial		
Perineal Membrane	4	4	4	Coronal		
Perineal Body	4	4	4	Sagittal		

€ 1-4 point visibility score according to El Sayed.⁷

termediate layer of smooth muscle composed by an outermost layer of longitudinal muscle and an innermost layer of circular muscle with an oblique muscle fibers in between; finally, an external layer called adventitia consisting of thin dense layer of connective tissue blending with the loose connective tissue which contains blood vessels, lymphatic vessels and nerve fibers present between pelvic organs. Functionally, the vagina is known to expand in order to hold what's inside it, be the sperm released by male penis during sexual intercourse, a baby during vaginal delivery, or the menstrual flow which includes the unfertilized egg, blood and pieces of mucosal tissue. Less attention, however, has received the fact that, through its paravaginal connective tissues, the vagina acts as an adhesive "glue" which plays a vital role in maintaining the correct position and stability of pelvic organs relative to the pelvic side walls. More specifically the vagina, together with a series of fascial condensations arising from its lateral aspect (paracolpia) and some ligaments (parametria), is continuous with several muscular and connective structures, namely the levator ani muscle and the endopelvic fascia. The latter envelopes the entire vaginal canal, extending from apex to perineum. In his classic paper⁵ DeLancey described the connective tissue support of the vagina as having 3 levels. Level I support is composed of the uterosacral/cardinal ligament complex that originates at the cervix and upper vagina and inserts at the pelvic sidewall and sacrum. This ligamentous complex suspends the uterus and upper vagina in its normal orientation. It helps maintain vaginal length and normal vaginal axis. Level II support comprises the paravaginal attachments that run through the length of the vagina and are suspended by the arcus tendineus fasciae pelvis (ATFP), a fibrous band that is attached in the front to the pubic bone and in the back to the ischial spine. Level III support is provided by the perineal membrane, perineal body, and superficial and deep perineal muscles, recently renamed by DeLancey as compressor urethrae and urethrovaginal sphincter. With regard to imaging, various techniques have been developed in search of accurate visualization and quantitative assessment of the vaginal canal, including vaginography combined with defecography¹⁰ and transperineal sonography:11 both are well suited for the static and dynamic examination but their drawbacks include high exposure to ionizing radiation and absence of information on surrounding soft tissue, and excessive dependence on operator skill, respectively. The advantages of MRI include non exposure to ionizing radiation, high soft-tissue contrast resolution and multiplanarity which allow clear depiction of all pertinent anatomy. First of all, the position of the hymen plane, which provides a universally accepted and consistently visible reference structure, could always be depicted clearly in the present study allowing easy identification of vaginal length, its orientation, and location of the perineal body. Hence, this reference line, coterminous with the clinical level described by Bump et al.,6 seemed to us preferable when compared to the midpubic line (MPL), i.e. a line extending along the long axis of the pubic bone as proposed by Singh et al.,12 because of the excessive variability in the inclination of the latter (see Figure 1a) potentially leading to erroneous measurements of established parameters and overdiagnosis of pelvic organ prolapse. Secondly, with regard to the vaginal morphology, there still seems to exist a lot of controversy in the literature and very little published data on normal pattern. Moreover, while some researchers reported that a flattened vagina on axial images is associated with loss of vaginal support,13 evidence is given in the present paper that its cross sectional configuration depends mainly on the distribution of the paravaginal attachments and that three vaginal shapes could consistently be recognized in healthy subjects with no prior parity and after cesarean delivery, as follows: a linear-shape (91%) in DeLancey level I; an H-shape or, less frequently, a W-shape (74% and 26%, respectively) in level II; and an U-shape (82%) in level III. Overall, with regard to anatomical identification at axial MR imaging, the upper third linear vagina was the most easily seen (average visibility score, 4); the middle third vagina was the most peculiar and variable in shape (average visibility, score 3); the lower third U-shaped vagina was the most difficult to be recognized as a distinct structure from adjacent structures (visibility score, 2). In such cases, proper obliquity of axial scan planes proved helpful to distinguish the various structures (see Figures 6 and 8). Besides the ability to depict vaginal configuration, the most striking finding of the present study is definite demonstration that (a) cesarean section left unaltered the vaginal and paravaginal anatomy; and (b) fascial condensation such as uterosacral, cardinal and round ligaments were seen at MRI more than occasionally. However, the frequency with which they could not be seen in women with normal pelvic support of both groups (up to 40%) seems to indicate that lack of visibility per se does not prove their absence or even rupture. For these reasons, absent visibility of ligaments should be interpreted with caution before assigning a verdict of pelvic support defect by keeping in mind potential limitations which frequently occur such as variation in normal anatomy or superimposed bowel loops. A more specific consideration should be deserved to the issue of vaginal morphology according to body position. Most likely, vaginal shape, as depicted in the present paper, corresponds to that of women during sleeping and/or sexual intercourse rather than walking, as images were taken with a conventional (horizontally oriented) MR scanner. Presumably, it can be hypothesized that vaginal axis inclination and paravaginal orientation might appear differently in upright position. Lastly, according to the well known theory that the vagina undergoes significant changes in its passive mechanical properties throughout pregnancy which recover post partum,14 it is interesting to note that no significant different values for vaginal and paravaginal structures were observed in the group of women of our study who received caesarian section when compared to nulliparous women.

CONCLUSIONS

The vagina is a fibromuscular tube capable of a high degree of distention, both during intercourse and particularly during childbirth, but also serves as the outlet for menstrual flow and is the primary supporting structure of female pelvic organs. Using high-resolution MR imaging with external coil allows visualization of vaginal and paravaginal attachments, fascial condensations called ligaments, and pelvic floor musculature with exquisite details in both nulliparae with normal pelvic support and in women who delivered by cesarean section. With no need for organ opacification for visualization, use of ionizing radiation or excessive dependence on operator skill and technology, precise visualization of MRI anatomy is the prerequisite for identifying normal features and discerning them from variations in the vaginal canal and its supporting structures. It is likely that early recognition of most common abnormalities might become the anatomic basis for interpretation of evacuation and voiding dysfunctions and will be important in patients with pelvic floor disorders for both selecting treatments and estimating their efficacy. These speculations need further investigation.

REFERENCES

- Tunn R, DeLancey JO, Quint FF. Visibility of pelvic organ support system structures in magnetic resonance images without an endovaginal coil. Am J Obstet Gynecol 2001; 184: 1156-1163.
- Chou Q, DeLancey JOL. A structured system to evaluate urethral support anatomy in magnetic resonance images. Am J Obstet Gynecol. 2001; 185: 44-50.
- Tunn R, DeLancey JOL, Howard D, et al. Anatomic variations in the levator ani muscle, endopelvic fascia, and urethra in nulliparas evaluated by magnetic resonance imaging. 2003; 188: 116-121.
- DeLancey JOL. Structural anatomy of the posterior pelvic compartment as it relates to rectocele. Am J Obstet Gynecol. 1999; 180: 815-823.
- DeLancey JOL. Anatomic aspects of vaginal eversion after hysterectomy. Am J Obstet Gynecol 1992; 166: 1717–28.
- Bump RC, Mattiasson A, Bo K, et al. The standardization of terminology of female pelvic organ prolapse and pelvic floor dysfunction. Am J Obstet Gynecol. 1996; 175: 10-17.
- El Sayed RF, Morsey MM, El Mashed SM, Abdel-Azim MS. Anatomy of the urethral supporting ligaments defined by dissection, histology, and MRI of female cadavers and MRI of healthy nulliparous women. AJR 2007; 189: 1145-1157.
- Kim JK, Kim YJ, Choo MS, et al. The urethra and its supporting structure in women with stress urinary incontinence: MR imaging using an endovaginal coil. AJR; 180: 1037-1044.

- 9. Cai Y. Revisiting old vaginal topics: conversion of the Müllerian vagina and origin of the "sinus" vagina. Int J Dev Biol. 2009; 53: 925-934.
- Vanbeckevoort D, Van Hoe L, Oyen R, et al. Pelvic floor descent in females: comparative study of colpocystodefecography and dynamic fast MR imaging. J Magn reson Imaging. 1999; 9: 373-377.
- Schaer GN, Koechli OR, Schuessler B, et al. Perineal ultrasound for evaluating the bladder neck in urinary stress incontinence. Obstet Gynecol. 1995; 85: 220-224.
- Singh K, Reid WMN, Berger LA. Assessment and grading of pelvic organ prolapse by use of dynamic resonance imaging. Am J Obstet Gynecol. 2001; 187: 71-77.
- Klutke C, Golomb J, Barbaric Z, Raz S. The anatomy of stress incontinence: magnetic resonance imaging of female bladder neck and urethra. J Urol. 1990; 143: 563-566.
- Feola A. Impact of pregnancy and vaginal delivery on the passive and active mechanics of the rat vagina. Am Biomed Eng. 2011; 39: 549-558.

Correspondence to:

Vittorio Piloni, M.D. Radiologist Iniziativa Medica - Imaging Centre Via Rialto 14 - Monselice (Padova) - 35043 Italy E-mail: vittorio.piloni@libero.it

Multidisciplinary UroGyneProcto Editorial Comment

To improve the integration among the three segments of the pelvic floor, some of the articles published in *Pelviperineology* are commented on by **Urologists, Gynecologists, Proctologists/Colo Rectal Surgeons** or **other Specialists**, with their critical opinion and a teaching purpose. Differences, similarities and possible relationships between the data presented and what is known in the three fields of competence are stressed, or the absence of any analogy is indicated. The discussion is not a peer review, it concerns concepts, ideas, theories, not the methodology of the presentation.

UROLOGIST

The manuscript on normal MR vaginal morphology by Vittorio Piloni is an excellent example how to proceed with the evaluation of new diagnostic techniques or new application. Although applied to the pelvic floor since almost a decade no real objective evaluation and classification of MRI findings of the female pelvic floor has been performed.

There are primarily two important main objectives that need to be addressed, if imaging of the pelvic floor is evaluated:

- 1. Is it used to proof a theory or a hypothesis or a pathophysiological concept.
- What is the clinical utility or the added value in everyday clinical practice, if compared to current techniques, such as pelvic ultrasound.

Addressing the first objective MRI is certainly a promising technique, as it has the capability of identifying structures that might not be visible with current techniques. In this regard the limitation of the MRI itself in the study have to be mentioned. The 1.5 T MRI apparently has limitations in the correct identification of ligamentous structures. This is elegantly described in the table 2 of the manuscript, which could serve as a reference table for further investigations in this field. Future developments and applications of higher levels of MRI (3 and more T MRI) could overcome low identification rates of certain anatomical structures such as cardinal ligaments, perineal body or endopelvic fascia (Wagenlehner et al. 2013).¹ Another important aspect is the dynamic part of anatomy. Functional MRI of the pelvis is an emerging and improving technique, which could be applied to correlate defective structures with defective function.

Addressing the second objective the added value is sometimes difficult to assess, as in urogynecology a careful investigation including history taking can enlight many clinical questions already (Wagenlehner et al. 2013).² Sonography also has improved considerably in the past decade, with regard to identifying important structures. However it has not come to the detail of identifying lig-

amentous structures, which are of paramount importance in the anatomy and functional processes of the pelvic floor (Wagenlehner et al. 2010).³ In this aspect novel imaging by MRI could be very important, when defective ligamentous structures could be identified in relation to their functional importance. Exact diagnosis could then be used to guide site specific repair perhaps more accurate than only applying physical exam techniques and sonography.

REFERENCES

- Wagenlehner FM, Del Amo E, Santoro GA, Petros P. Live anatomy of the perineal body in patients with third-degree rectocele. Colorectal Dis. 2013; 15: 1416-22.
- Wagenlehner FM, Liedl B, Bschleipfer T, Petros PE. Comment on Nager: the urethra is a reliable witness: simplifying the diagnosis of stress urinary incontinence. Int Urogynecol J. 2013; 24: 1413-4.
- Wagenlehner FM, Bschleipfer T, Liedl B, Gunnemann A, Petros P, Weidner W. Surgical reconstruction of pelvic floor descent: anatomic and functional aspects. Urol Int. 2010; 84: 1-9.

F. Wagenlehner

Clinic for Urology, Pediatric Urology and Andrology Justus-Liebig-University Giessen, Germany Florian.Wagenlehner@chiru.med.uni-giessen.de

GYNECOLOGIST

The pelvic floor remains a mystery for most clinicians. Until very recently, all anatomical knowledge has been derived from cadaveric dissections where the pelvic diaphragm is by definition collapsed. Live pelvic floor anatomy is vastly different from cadaveric anatomy. It is my belief that many of the problems which have arisen from large mesh implants can be traced back to the method of teaching, exclusively in cadavers. We, as practising surgeons, need to disregard cadaveric anatomy. The whole pelvic floor anatomy has now to be re-set in dynamic live anatomy terms. Dr Piloni is one of the pioneers of the imaging of pelvic floor anatomy. Works such as this on the anatomy of the vagina, its ligaments and muscles is critically important, because without normal reference points, we can never develop the methodology to accurately assess dysfunction Dynamic 2D transperineal ultrasound is cheap and helpful as regards understanding the movement of organs and muscles on coughing and straining. Unfortunately, dynamic transperineal ultrasound cannot be accurately measured. The other problem with 2D ultrasound is the potential for distortion of the image. MRI is considered more accurate, but even here, up to 40% of structures in Dr Piloni's images were not well defined. The more important question as regards im-aging is "What are we looking for". What do we write on the imaging request form?

My own imaging investigations had two major objectives, to gain insights into pelvic floor function and dysfunction and to test the Integral Theory's predictions for truth or falsity.

Within this limited context, I would like to comment on some of Dr Piloni's findings based on my own investigations^{1.4} and many thousand of transperineal ultrasounds over the past 20 years. I can confirm his findings that "the upper vagina had an horizontal, linear shape in over 91%; the middle vagina an H-shape".

We assessed the vaginal axis differently from Dr PIloni. We checked the organ compression normally seen on straining. During effort, the upper part of the vagina was stretched backwards and downwards against the perineal body. Compression of level 2 on standing lateral X-ray appeared to be related to the angle of the upper vagina to the horizontal at rest. In 23 patients in whom the angle was 450 or more to the horizontal, only 2 demonstrated significant angulation of the upper vagina and therefore compression of level 2 on straining. In contrast, all 27 patients with an angle less than 450 to the horizontal demonstrated both vaginal angulation and compression. In a live anatomical study, we examined the perineal body again differently from Dr Piloni. We measured its total length which averaged approximately 4 cm. The relevance of muscle forces to the three anatomical levels of support, the cardinal/uterosacral ligament complex (level 1), the rectovaginal fascia (level 2) and the perineal body (level 3), was analyzed. We found that the 3 directional forces operated normally even in the cases where the lax connective tissue prevented organ rotation and compression of level 2. We biopsied the suspensory ligaments. Histology demonstrated smooth muscle and nerves in the suspensory ligaments, indicating an active contractile role for these structures.

REFERENCES

- Petros PE and Ulmsten U Role of the pelvic floor in bladder neck opening and closure: I muscle forces. Int J Urogynecol and Pelvic Floor, 1997; 8: 74-80.
- Petros PE and Ulmsten U Role of the pelvic floor in bladder neck opening and closure: II vagina. Int J Urogynecol and Pelvic Floor, 1997; 8: 69-73.
- 3. Petros PE Vault prolapse 1: dynamic supports of the vagina, Int J Urogynecol and pelvic floor. 2001; 12: 292-295.

 Wagenlehner F. M. E., Del Amo E, G. A. Santoro GA and P. Petros. Live anatomy of the perineal body in patients with third-degree rectocele. Colorectal Dis. 2013; 15: 1416-22.

P. Petros St Vincent's Hospital, University of NSW, Sydney Australia pp@kvinno.com

COLORECTAL SURGEON

The excellent paper on MR imaging of vagina, paravaginal attachments and ligaments, gives some ideas to Coloproctologists. Rectocele and rectoanal intussusception are related to changes of rectal morphologies and dynamics and inevitably there are also attendant alterations of vagina. MRI pelvic findings, measured as suggested by Vittorio Piloni, will be useful to evaluate the qualitative and quantitative alterations of vaginal morphology: the close connection between posterior wall of vagina and anterior wall of rectum will be better defined and it could help to choose the best surgical option, if prosthetic or resective. Moreover the MR evaluation of paravaginal attachments and ligaments offers a hint of truth on performance of these anatomic landmarks. The anatomic anchor of ligaments on vagina and rectum and their influence on rectal static will be better studied: simultaneous pathophysiology of pelvic organ prolapses and rectal diseases will be better understood. Thank you dr. Piloni!

> Filippo Pucciani Dipartimento di Chirurgia e Medicina Traslazionale Università di Firenze filippo.pucciani@unifi.it

AUTHOR'S REPLY

For some aspects, pelviperineologists seem to be a number of different inhabitants living around a lakeshore, with some of them standing side-by-side and others on opposite shores. Accordingly, different views and perspectives of the same reality are perceived by their eyes. Nevertheless, should a windy air drift arise from one side of the "lake", it will inevitably produce an effect on the other shore which, occasionally, could be even more resounding. This is the case which has been encountered with the two most common clinical problems, i.e. urinary incontinence and rectocele, with much debate between the involved specialists (urologist vs gynecologist, and gynecologist vs coloproctologist, respectively) including the issues of terminology, classification and treatment. Undoubtedly, the intuition of the Editor to obtain a comment on my paper from Petros, Wegenlehner and Pucciani was great: potentially, a hornet's nest might have been stirred up, ranging from interest to curiosity, indignation or controversy. As it would have been expected, however, rather than a unitary thought, just a sort of side-to-side dialogue between "neighbours" emerged, and no more than a trend towards the need for better integration of different specialists onto a mutual society. Probably, as a radiologist familiar with all the three physical sources of diagnostic imaging (X-ray, Ultrasonography, and MRI) my privilege comes from the capability to see through the barriers of pelvic floor compartments, thus overcoming the limitations of the other perineologists.

Chronic pelvic pain syndrome in women. Review and preliminary results with low-energy extracorporeal shock wave therapy

ANDREA MENEGHINI¹, MONICA TREVISAN³, EFTHYMIA LAMPROPOULOU³, NICOLA MENEGHINI²

¹ Padua Teaching Hospital, Advanced Technology in Rehabilitation Lab, Department of Orthopaedic Rehabilitation

² School of Medicine, University of Padua

³ School of Specialization in Physical Medicine and Rehabilitation, Department of Neuroscience, University of Padua

Abstract. Introduction: Chronic Pelvic Pain Syndrome (CPPS) is a highly prevalent and very debilitating clinical condition, with a significant impact on the social, working and family activities, negatively affecting the quality of life. Currently there is not yet an satisfying treatment. Several therapeutic options have been proposed and experimented with some results, but in certain patients they are all ineffective. Extracorporeal Shock Wave Therapy (ESWT) could be a new secure and promising approach for this condition. *Aim of the study:* To describe our experience about the effects of three cases of female CPPS. *Materials and Methods:* Three women suffering from CPPS underwent four weekly sessions ESWT (3000 SW, 3 Hz, 0,25 mJ/mm2) with the aim to reduce their pain. Basal and 2 follow-up assessments were conducted using NRS pain score and recording the consumption of medications. Results: In one case we observed a partial improvement on pain, in the second one no benefit and in the last one an almost complete disappearance of the pain. No adverse events were registered. *Discussion and Conclusions:* Although our result are discordant, Low-energy ESWT could represent a new promising treatment for CPPS as it is simple, non-invasive, painless, well tolerated, apparently secure, but more studies are needed to discover the mechanisms through which ESWT acts on the pain and to define the optimal parameters and the better approach to use in clinical practice.

Keywords: Woman's pelvic pain; Chronic pelvic pain syndrome; ESWT; Shock wave therapy; Quality of life.

INTRODUCTION

Chronic pelvic pain Syndrome (CPPS) is a highly prevalent condition which can present a major challenge to health care providers due to its complex aetiology and poor response to therapy.^{1,2} Much of the research examining chronic or recurrent pelvic pain in women has been hampered by the lack of a consistent definition.²

CPPS is a very debilitating clinical condition with a significant impact on the social, working and family activities, negatively affecting the quality of life.

There is a great variability of prevalence in literature,³ from $2.1^{4.5}$ to 43.4%,⁶ due to the definition used, the characteristics and quality of the studies and the cultural characteristics of the population studied.

Pelvic pain is an understated and major problem. The best available figures suggest the number of women in the UK with chronic pelvic pain as 1 million (compared with 1.6 million adults with low back pain).⁷ CPPS is the reason of 10% outpatient gynaecological visits, 40% diagnostic laparoscopy and 10-15% hysterectomy in the USA⁸. Amongst males, CPPS can affect 10%-15% of the population and results in nearly 2 million outpatient visits each year.⁹

Diseases characterized by pain have a documented higher prevalence in females.^{10, 11} In particular abdominal and perineal pain syndromes are sharply more frequent among women, because of anatomy, hormonal conditions, and reproductively aspects.¹² Besides epidemiological studies have shown differences between women and men's pain perception.¹⁰

TERMINOLOGY AND DEFINITIONS

The International Association for the Study of Pain (IASP) defined pain as "an unpleasant sensory and emotional experience associated with actual or potential tissue damage, or described in terms of such damage".^{13, 14}

Definitions and classifications of *chronic pelvic pain* (CPP) have evolved from the mid-1990s under the thrust of

expert groups and scientific societies involved on this type of pain. Indeed, classic definitions and classifications were based on the notion of organ disease and usual medical process (infectious, inflammatory, metabolic) and did not allow a proper understanding of functional pathologies.¹⁵

Apte G et al.¹⁶ define *pelvic pain* as pain arising from the visceral or somatic system and encompasses structures supplied by the nervous tissue from the 10th thoracic spinal level and below. When this pain is recurrent or persistent and associated with symptoms, suggesting involvement of the musculoskeletal, gynecological, urological or gastrointestinal systems and the absence of inflammation or other specific pathology we have a *pelvic pain syndrome*, while *chronic pelvic pain* (CPP) is defined as non-malignant pain perceived in the structures related to the pelvis that has been present for more than 6 months or has a non-acute pain mechanism of shorter duration.¹⁶

The definition of a chronic pelvic pain theoretically assumes that three components are present: the same pain, its chronic character and pelvic-perineal topography. Nevertheless the definition is more complex and overcomes these three aspects because chronic pain is not only a symptom based on a notion of duration but a syndrome associating various conditions, the chronic pain syndrome.¹⁵

More recently the European Association of Urology has defined *chronic pelvic pain* as chronic or persistent pain perceived in structures related to the pelvis of either man or woman, that is often associated with negative cognitive, behavioral, sexual and emotional consequences as well as with symptoms suggestive of lower urinary tract, sexual, bowel, pelvic floor or gynecological dysfunction.

CPP is a frequent and difficult problem because, despite the quality and diversity of diagnostic procedures, no relevant aetiology will be found in 30 to 40 % of all cases.¹⁷

Indeed chronic pelvic pain may be subdivided into "*specif-ic disease-associated pelvic pain*", if it is related to a welldefined classical pathology (such as infection or cancer) and "*chronic pelvic pain syndrome*" when it is not associated to an obvious pathology. Hence CPPS is the occurrence of CPP, often associated with negative cognitive, behavioral, sexual or emotional consequences (depression, anxiety, fears about pain or its implications, unhelpful coping strategies, and distress in relationships, catastrophic interpretation of pain, sense of helplessness), as well as with symptoms suggestive of lower urinary tract, sexual, bowel or gynaecological dysfunction, in the absence of proven infection or other obvious local pathology that may account for the pain.¹

Confusingly, a patient may have a well-defined pelvic condition concurrently with chronic pelvic pain syndrome.^{7,18}

Pain perception in CPPS may be focused within a single organ, more than one pelvic organ and even associated with systemic symptoms such as chronic fatigue syndrome (CFS), fibromyalgia (FM) or Sjögren's syndrome. When the pain is localised to a single organ, some specialists may wish to consider using an endorgan term such as prostate pain syndrome, bladder pain syndrome, urethral pain syndrome, chronic anal pain syndrome. When the pain is localised to

TABLE 1. - The EAU classification of chronic pelvic pain syndromes.

more than one organ site, the term CPPS should be used.

As more information is collected suggesting that the CNS is involved, and indeed may be the main cause of many CPP conditions (e.g., bladder, genitalia, colorectal or myofascial), there is a general tendency to move away from end-organ nomenclature.

Perineal pain syndrome should be mentioned: it is a neuropathic-type pain that is perceived in the distribution area of the pudendal nerve, and may be associated with symptoms and signs of rectal, urinary tract or sexual dysfunction; in this condition there is no proven obvious pathology. It should be distinguished from pudendal neuralgia which is a specific disease associated with pelvic pain that is caused by nerve damage.¹

We report below (Table 1) the EAU classification of chronic pelvic pain syndromes,¹ set up according to the axis system used by IASP; it may be a useful tool for clinical purpose:

Axis I		Axis II	Axis III	Axis IV	Axis V	Axis VI	Axis VII	Axis VIII
Region		System	End-organ as pain syndrome as identified from Hx, Ex, Ix	Referral characteristics	Temporal characteristics	Character	Associated symptoms	Psychological symptoms
Chronic Pelvic Pain	Specific disease associated pelvic pain OR Pelvic Pain Syndrome	Urological Gynaecological Gastrointestinal Peripheral nerves Sexological Psychological Musculo- skeletal	Prostate Bladder Scrotal Testicular Epididymal Penile Urethral Post- vasectomy Vulvar Vestibular Clitoral Endometriosis associated CPPS with cyclical exacerbation Dysmenorrh- oea Irritable bowel Chronic anal Intermittent chronic anal Intermittent chronic anal Pudendal pain syndrome Dyspareunia Pelvic pain with sexual dysfunction Any pelvic organ Pelvic floor muscle Abdominal	Suprapubic Inguinal Urethral Penile/ clitoral Perineal Rectal Back Buttocks Thighs	ONSET Acute Chronic ONGOING Sporadic Cyclical Continuous TIME Filling Emptying Immediate post Late post TRIGGER Provoked Spontaneous	Aching Burning Stabbing Electric	UROLOGICAL Frequency Nocturia Hesitance Dysfunctional flow Urge Incontinence GYNAECOLOGICAL Menstrual Menopause GASTROINTESTINAL Constipation Diarrhoea Bloatedness Urge Incontinence NEUROLOGICAL Dysaesthesia Hyperaesthesia Allodynia Hyperalegesie SEXUOLOGICAL Satisfaction Female dyspareunia Sexual avoidance Erectile dysfunction Medication MUSCLE Function impairment Fasciculation CUTANEOUS	ANXIETY About pain or putative cause of pain Catastrophic thinking about pain DEPRESSIOI Attributed to pain or impact of pain Attributed to other causes Unattributed PTSD SYMPTOMS Re- experiencing Avoidance

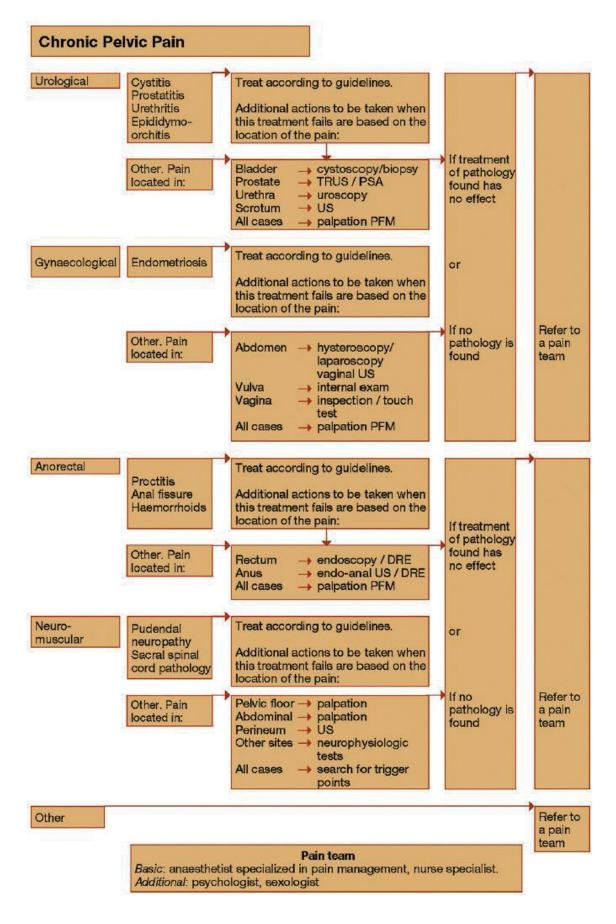

Figure 1. – Algoritm for the diagnosis and treatment of CPP:⁴⁶ DRE = digital rectal examination; PSA = prostate-specific antigen; US = ultrasound; PFM = pelvic floor muscle; TRUS = transrectal ultrasound.

Chronic pelvic pain syndrome in women. Review and preliminary results with low-energy extracorporeal shock wave therapy

Physiopatology of CPPS

Pain in the pelvic region can arise from musculoskeletal, gynecologic, urologic, gastrointestinal, and/or neurological conditions. Such pain can involve both the somatic (T12-S5) and visceral (T10-S5) systems, making the differential diagnosing challenging.¹⁶

CPP mechanism may involve:

1. Ongoing acute pain mechanisms¹⁹ (such as those associated with inflammation or infection), which may involve somatic or visceral tissue.

2. Chronic pain mechanisms, which especially involve the central nervous system. $^{\rm 20,21}$

3. Emotional, cognitive, behavioural and sexual responses and mechanisms.²²⁻²⁵

In most cases of CPP, ongoing tissue trauma, inflammation or infection is not present.²⁶⁻²⁹ However, recurrent trauma, infection or ongoing inflammation may result in CPP in a small proportion of cases. For this reason the early stages of assessment include looking for these pathologies.³⁰

A nociceptive event actives acute pain mechanisms (direct activation of the peripheral nociceptor transducers), but could also generate a sensitisation of the nociceptor transducers, thus magnifying the afferent signalling. There may be activation of the so-called silent afferents. The increased afferent signalling is often a trigger for the chronic pain mechanisms that maintain the perception of pain in the absence of ongoing peripheral pathology.^{31,32}

Possible mechanisms by which the peripheral transducers may exhibit an increase in sensibility are:

1. modification of the peripheral tissue, so the transducers become more exposed to peripheral stimulation;

2. increase in the chemicals that stimulate the receptors of the transducers;³³

3. modifications in the receptors that make them more sensitive.

In general, the first two mechanism lower the threshold of activation of transducers, the third one increases responsiveness to external stimuli.¹

At the spinal level three processes are involved in central sensitization:

Changes in existing protein activity (post-translational processing);

- changes in genetic transcription of proteins;

- structural changes in neuron connectivity.

The first process is the earliest (within minutes); the latter two processes may occur within days.^{34,35}

The result is that a stimulus produces a magnified evoked response in these neurons.¹

CPPS is probably manifested as a myofascial pain syndrome with an abnormal tone of the pelvic floor muscles, and a neurological component has become increasingly apparent, associated with dysfunctional effects.^{36,37,38} Myofascial dysfunction of the pelvic floor has been implicated in CPP conditions as both a causative and associated factor responsible for pain.³⁶⁻⁴⁰

Many of the complaints are closely connected to the autonomous nervous system, and the interplay between smooth and cross-striated muscles. Acute and chronic inflammations occurring via the sympathetic endplate might be involved, leading to the endogenous generation of pain via nociceptive nerve endings and receptors. Certain kinds of psychological stress can lead to abnormal electromyographic activity and to myofascial pain syndromes.⁴¹

Anymore, in the pain syndromes, the role of the nervous system in generating the sensations is thought to be pivotal, but the term "syndrome" indicates that, although peripheral mechanisms may exist, CNS neuromodulation may be more important and systemic associations may occur; "syndrome"



Figure 2. - Duolith SD1 Storz Medical.

takes into account the emotional, cognitive, behavioural, sexual and functional consequences of the chronic pain.¹

Diagnosis of CPPS

Diagnosis of CPPS is based on symptoms and on exclusion of obvious diseases than could cause pain.⁴²

The presenting symptoms for many of the known causes of chronic pelvic pain (CPP) are often similar and non-specific, making it difficult to differentiate between causes.^{1,2} Chronic infection, inflammation, neuropathy, pelvic floor muscle dysfunction, autoimmune disease, and neurobehavioral disorders are among the postulated etiologies, although no single factor is thought to be the cause.⁴³

At any rate, to identify the cause of dysfunction, a systematic approach to examination is essential. Such an approach provides the practitioner the best ability to: (1) appraise relevant historical findings; (2) clinically examine their patients by anatomical region; (3) identify specific mechanical and motor control dysfunctions; (4) determine the level of nervous system sensitization; and (5) evaluate the extent of biopsychosocial involvement in the patient's condition.¹⁶

While the history may indicate pain from a pelvic source, consideration for referred pain from structures outside the pelvic region should not be overlooked.^{1,44}

System investigations should be guided by the medical history and examination to exclude and/or identify end organ pathology.⁴⁵ Laboratory, imaging, neurophysiological studies, endoscopy and laparoscopy can help the physician to make a diagnosis.⁴⁶

Fall et al.⁴⁶ proposed an algorithm for diagnosis and management of chronic pelvic pain (Figure 1).

Treatment of CPPS

Various drugs are used individually and in various combinations to reduce pain and improve quality of life in patients with CPPS:^{1,46} simple analgesics and NSAIDs, opioids, antidepressants, anticonvulsivants, antibiotics, a-receptor blockers, and 5a-reductase inhibitors (5-ARIs). A certain group of patients may benefit from these therapies, but often side-effects may predominate over possible treatment effects, thus minimising the benefit to the patient.^{46,47} Other therapeutic options are represented by nerve blocks. Sacral neuromodulation, Botulinum toxin, TENS, triggerpoints' massage, electromagnetic treatment, acupuncture, cognitive behavioural therapy, and biofeedback and relaxation training, hyperthermia, and phytotherapy.^{43,46,47} In the latest years some studies have proposed ESWT for treatment of CPPS 43,47,48,49,50

Low-energy ESWT could affect CPPS by several mechanisms, such as reducing passive muscle tone, hyperstimulating nociceptors, interrupting the flow of nerve impulses, or influencing the neuroplasticity of the pain memory. Human data for the indication of CPPS are not available for any of these mechanisms. The number of shock waves and the energy level chosen were purely empirical, and many technical questions (eg. the impact of prostate volume) remain unanswered.^{47,49}

Despite this limits, this approach might represent an advance in the treatment of CPPS, thanks to its benefits: the possibility of outpatient execution, no need for anaesthesia, lack of side-effects, easy repeatability.⁴⁷

ESWT-associated pain alleviation based on hyperstimulation of nociceptors was intended to interrupt the flow of nerve impulses.^{51,52} Furthermore, ESWT-induced revascularization processes can alleviate pain and help to heal tissue.^{47,53} The stimulation of microvascularization and reduction in muscle tone after applying SWs is demonstrated.⁵⁴

ESWT possibly influence the neuroplasticity of the 'pain memory'.⁴⁸ The prolonged lack of effective pain therapy could lead to a reinforcement of negative impulses (pain) in the brain. Long-term fixation of these impulses could result in the development of a particular pain memory. By minimal pain impulses, ESWT could break through this negative-conditioned pain memory and induce a sort of "reprogramming", resetting the pain.⁵⁵ This theory might explain, for example, why it is possible to influence an area of pain located some distance from the treatment locus.^{47,48}

The periprostatic pelvic floor muscles are also influenced by the therapy, therefore local muscle relaxation could be causing the disorder improving as the result of a reduction in functional muscle shortening.

Zimmerman et al. supported the hypothesis that the underlying effective mechanisms are not just local alterations, but associated with many factors, because the pain reduction by SWs remained effective over a period of several weeks.⁴⁷

PATIENTS AND METHODS

We treated three women suffering from CPPS with four weekly sessions ESWT with the aim to reduce their pain (all three patients reported a pain intensity 9/10 at NRS). After giving to each patient detailed information about potential benefits and risks of the procedure, treatment was conducted using a standard electromagnetic SW device (DUOLITH SD1, Storz Medical Tägerwilen, Switzerland) (Figure 2), following a protocol based on literature parameters: 3000 focused shock waves, frequency 3 Hz, energy level 0,25 mJ/mm2.⁴⁷ Follow-up assessment was carried out one week and eight months after treatment.

All three patients had already tried several common treatment (drugs, infiltrations, anesthetic blockade, sacral neuromodulation, dilatation, acupuncture, supplements) before coming to our attention. Other information about these patients is reported below:

S.M.A., 49 years-old, BMI 23,1, previous appendicectomy, sphincterotomy for anal fissure complicated by abscess, two vaginal deliveries (the first with episiotomy, the second with lacerations), normal intestinal function, regular menstrual cycle. Reported symptoms: intense anal and gluteal pain, lasting for 6 years, absent at night and increasing during the course of the day, worsening during menstrual cycle, associated with anal pricking, daily rectal tenesmus and anxiety. Physical examination, in particular rectal exploration, pointed out tenderness in the region between anus and right ischiatic spine and in correspondence of tendineous centre of perineum. No abdominal, genital and anal alterations were found at physical examination, anoscopy and sigmoidoscopy, except for scars of previous surgery.

P.G., 69 years-old, BMI 18,3, regular intestinal function, previous colecistectomy, surgery for anal fissure, exeresis of an anal polipo, a vaginal delivery, hysterectomy and ovariectomy. Reported symptoms: chronic intense bruising anal pain (mostly during defecation), associated with rectal tenesmus and anxiety.

Physical examination revealed abdominal bloating, painful trigger points of the levator ani, no other perineal, anal, genital abnormalities.

M.Z., 60 years-old, BMI 20,3, regular intestinal function, two vaginal delivery (both with episiotomy), dysmenorrhoea before the first pregnancy, previous appendicectomy, hysterectomy for endometriosis, surgical treatment for crural hernia, exeresis mammary nodule, exeresis pulmonary hamartoma, osteoporosis, laminectomy for lumbar stenosis (L4-L5). Reported symptoms: intense bruising anal and low-back pain, associated with pollachiuria, urgence, vescical tenesmus (rare rectal tenesmus), intestinal bloating, flatulence, anxiety. Physical examination showed abdominal bloating, tenderness in correspondence of coccyx and ischiatic spine, vulvar and vestibular pain, no other perineal, anal, genital abnormalities.

In literature, all studies on ESWT in CPPS describe a perineal approach (patients were supine and the probe was positioned on the perineum). Indeed, we wanted to try a new approach: patients were positioned in lateral decubitus and the probe on the most painful point for half treatment (1500 SW) and then on the gluteal region (at the emergence of pudendal nerve from pelvis both in left then in right part) for the second half treatment (1500 SW), with the intent to interfere with the pudendal nerve transmission.

The pudendal nerve comprises the anterior branches of the ventral rami from S2 to S4. It exits the pelvis through the greater sciatic foramen and reenters the pelvis through the lesser sciatic foramen, passing between the sacrospinous ligament anteriorly and sacrotuberous ligament posteriorly, while wrapping behind the ischial spine. Once in the perineal area, the pudendal nerve travels within the Alcock's (pudendal) canal, a tunnel created by the overlying parietal fascia covering the obturator muscle. The nerve is accompanied by the pudendal artery and, vein, and nerve to the obturator internus through the pudendal canal. The pudendal canal is located on the medial aspect of the obturator internus covered by the obturator fascia. Once the nerve reenters the pelvis it divides into three branches that are named for the structures they innervate.

The first branch of the pudendal nerve, the nerve to the levator ani, arises just proximal to the pudendal canal and supplies motor function to the external anal sphincter and perianal skin. The second branch, also known as the perineal branch, provides sensation to the perineal skin,vaginal tissues,and vestibule, as well as motor fibers to the external urethral sphincter. The third branch innervates the anal sphincters. The pudendal nerve provides sensory innervation to an area defined by the inferior pubic ramus, labio-crural folds, and the intergluteal fold. The pudendal nerve converges on the area of the dorsal horn shared with the cervix, uterosacral, and vulvovaginal area. The pudendal nerve is a mixed sensory and motor nerve, often lending to concurrent motor and sensory symptoms.¹⁶

RESULTS

In the first case NRS before ESWT was 9/10; at oneweek follow up was 9/10; at the 8 months follow-up it was variable from 5/10 (during the day) to 8/10 (in the evening). It was referred that, although pain was intense at certain times of the day, no analgesic drugs were taken.

In the second case NRS before ESWT was 9/10 and did not change at the follow-up assessments. Pharmacological therapy remained the same compared to before treatment.

In the third case NRS before therapy was 9/10 and gradually decreased during the treatment; at one week followup NRS was 2/10 and kept the same at 8 months, with no need to assume analgesic drugs.

No adverse effects occurred altogether.

DISCUSSION

Chronic pelvic pain (CPP) is a highly prevalent and debilitating clinical condition with a significant impact on the social, working and family activities of women, negatively affecting their quality of life.

Identifying the pain generators and effectively treating this condition is a formidable challenge and this explains the tendency for pelvic pain to become chronic.¹ Numerous patients face frustration from the inadequate effects of treatment following multiple repeated attempts to cure this disorder. Recently, multi-modal treatment approaches and the utilization of complementary and alternative medicine (CAM) strategies have been suggested as potential treatment options for CP/CPPS.⁴³

Some recent studies have suggested the potential role of ESWT within the therapeutic pathway for CPPS. Actually five studies^{43,47,48,49,50} on male and just one⁵⁶ on female CPPS have been issued in literature. The authors reported promising results of this kind of treatment, with an important reduction of pain and an improved quality of life.

In our experience three women with CPPS have been treated with ESWT, using parameters based on Vahdatpour's work (4 sessions, 3000 SW, 3 Hz, 0,25 mJ/mm2).⁵⁰ All three women suffered from intense pain (NRS score pre-treatment 9/10). According to literature, no pain or discomfort was felt by patients (no anaesthesia was required), and no apparent side-effects or complications occurred, suggesting that this therapy is painless, secure and well tolerated.

Results at follow-up assessment were different between the three patients: the first one reported a partial pain reduction (as demonstrated by lower NRS score in some hours of the day and suspension of pharmacologic therapy), the second one had no effect from ESWT, while the third one obtained an important improvement of her pain (NRS score post-treatment 2/10).

It would take a wider sample to obtain meaningful data, just three cases are too few. Thus we formulated some assumptions about the possible reasons of such different effects: the pain in the three patients could have a different origin and mechanism (let think about the variability in patients' histories), therefore a same therapy could be effective in some cases but not in other; the parameters used (determined empirically) were maybe inadequate for at least one of the three patients, that means that therapy should be customized on patient; besides 4 sessions could be too few to obtain a significant result, in fact in other experiences until 11 sessions were given; the original transgluteal approach, that was thought to have the effect of modulate the transmission of the pudendal nerve, could be more effective than the classic perineal one in some patients but not in all of them, probably because in "non-responders" the pudendal nerve is not heavily involved in the pain mechanisms,

but pain originates in other anatomical structures, such as muscles or bowels.

CONCLUSIONS

CPPS is a frequent condition, often associated with negative cognitive, behavioral, sexual or emotional consequences, compromising the quality of life. Between various therapeutic approaches, most of the time ineffective, ESWT represents a new promising treatment for CPPS: it is simple (it is an outpatient procedure), non-invasive, painless (it does not require anaesthesia), well tolerated, apparently secure. Although our results are discordant, some studies in literature report benefits of this treatment in patients with CPPS (both males and females). It means that some effect of ESWT on CPPS exists, but more studies are needed to discover the mechanisms through which ESWT acts on the pain and to define the optimal parameters and the better approach to use in clinical practice

DISCLOSURES

The Authors declare that there are no conflicts of interest. This research received no grant from any funding agency in the public, commercial or not-for-profit sectors.

REFERENCES

- 1. Engeler D, Baranowski AP, Borovicka J, Cottrell A, Dinis-Oliveira P, Elneil S, Hughes J, Messelink EJ, Van Ophoven A, Reisman Y, Williams AC de C. Guidelines on Chronic Pelvic Pain. European Association of Urology 2014.
- Dick ML. Chronic pelvic pain in women: assessment and management. Aust Fam Physician. 2004 Dec; 33(12):971-6.
- Latthe P, Latthe M, Say L, Gulmezoglu M, Khan KS. WHO systematic review of prevalence of chronic pelvic pain: a neglected reproductive health morbidity. BMC Public Health. 2006; 6:177. doi: 10.1186/1471-2458-6-177.
- Rulin MC, Davidson AR, Philliber SG, Graves WL, Cushman LF. Long-term effect of tubal sterilization on menstrual indices and pelvic pain. Obstet Gynecol. 1993; 82: 118-121.
- Zondervan KT, Yudkin PL, Vessey MP, Dawes MG, Barlow DH, Kennedy SH. Prevalence and incidence of chronic pelvic pain in primary care: evidence from a national general practice database. Br J Obstet Gynaecol. 1999; 106: 1149-1155. doi: 10.1111/j.1471-0528.1999.tb08140.x.
- Zondervan KT, Yudkin PL, Vessey MP, Jenkinson CP, Dawes MG, Barlow DH, et al. The community prevalence of chronic pelvic pain in women and associated illness behaviour. Br J Gen Pract. 2001; 51: 541–547
- 7. Baranowskil AP, Lee J, Price C and Hughes J. Pelvic pain: a pathway for care developed for both men and women by the British Pain Society. Br J Anaesth 2014; 112(3): 452-9.
- Gelbaya TA, Bch MB, El-Halwagy HE. Focus on primary care: chronic pelvic pain in women CME reviw article. Obstetrical and Gynecological Survey, 2001; 56; 12: 757-763.
 Murphy AB, Macejko A, Taylor A, Nadler RB. Chronic pro-
- statitis management strategies. Drugs. 2009; 69: 71-84.
- Unruh AM. Gender variations in clinical pain experience. Pain 1996; 65: 123-167.
- 11. Berkley KJ. Sex differences in pain. Behavioural and Brain Sciences 1997; 20: 371-380.
- Berkley KJ, Holdcroft A. Sex and gender differences in pain. In: Wall PD e Melzack R (eds) Textbook of pain. Churchill Livingstone, Edinburgh 1999; cap 41, pp. 951-965.
- Anon. Classification of chronic pain. Descriptions of chronic pain syndromes and definitions of pain terms. Prepared by the International Association for the Study of Pain, Subcommittee on Taxonomy. Pain Suppl 1986; 3:221-6.
- 14. Anon. Classification of chronic pain: descriptions of chronic pain syndromes and definitions of pain terms. In: Merskey H, Bogduk N, editors. Task force on taxonomy. International association for the study of pain. 2nd ed. Seattle: IASP Press; 1994.

- Delavierre D, Rigaud J, Sibert L, Labat JJ. Definitions, classifications and terminology of chronic pelvic and perineal pain. Progrès en urologie 2010; 20: 853-864.
- Apte G, Nelson P, Brisme e JM, Dedrick G, Justiz RIII, Sizer PS Jr., Chronic Female Pelvic Pain-Part 1: Clinical Pathoanatomy and Examination of the Pelvic Region. Pain Practice, Volume 12, Issue 2, 2012 88–110. doi: 10.1111/ j.1533-2500.2011.00465.x. Epub 2011 May 26.
- Dellenbach P, Rempp Ch, Haeringer M Th, Simon Th, Magnier F, Meyer Ch. Douleur pelvienne chronique: diagnostic et traitement. Gynécol Obstét Fertil 2001; 29: 234-43
- 18. RCOG. The Initial Management of Chronic Pelvic Pain. Ed2 Green Top 41. London: Royal College of Obstetricians and Gynaecologists, 2012.
- Linley JE, Rose K, Ooi L, et al. Understanding inflammatory pain: ion channels contributing to acute and chronic nociception. Pflugers Arch. 2010 Apr; 459(5): 657-69.
- Serap Kaya, Linda Hermans, Tine Willems, Nathalie Roussel and Mira Meeus, Central Sensitization In Urogynecological Chronic Pelvic Pain: A Systematic Literature Review. Pain Physician 2013; 16: 291-308. ISSN 1533-3159.
- McMahon SB, Dmitrieva N, Koltzenburg M, et al. Visceral pain. Br J Anaesth 1995 Aug;75(2):132-144.
- Bergeron S, Khalifé S, Glazer HI, et al. Surgical and behavioral treatments for vestibulodynia: two-and one-half year follow-up and predictors of outcome. Obstet Gynecol. 2008 Jan;111(1): 159-66.
- Tripp DA, Nickel JC, Wang Y, et al. Catastrophizing and paincontingent rest predict patient adjustment in men with chronic prostatitis/chronic pelvic pain syndrome. J Pain 2006 Oct; 7(10): 697-708.
- Tripp DA, Nickel JC, Fitzgerald MP, et al. Sexual functioning, catastrophizing, depression, and pain, as predictors of quality of life in women with interstitial cystitis/painful bladder syndrome. Urology. 2009 May; 73(5): 987-92.
- Nickel JC, Tripp DA, Pontari M, et al. Psychosocial phenotyping in women with interstitial cystitis/painful bladder syndrome: a case control study. J Urol 2010 Jan; 183(1): 167-72.
- Abrams PA, Baranowski AP, Berger RE, et al. A new classification is needed for pelvic pain syndromes--are existing terminologies of spurious diagnostic authority bad for patients? J Urol 2006 Jun; 175(6): 1989-90.
- 27. Baranowski AP, Abrams P, Berger RE, et al. Urogenital paintime to accept a new approach to phenotyping and, as a consequence, management. Eur Urol 2008 Jan; 53(1): 33-6.
- Baranowski AP, Abrams P, et al. (2008). Urogenital Pain in Clinical Practice. New York, Informa Healthcare.
- Hanno P, Lin A, Nordling J, et al. Bladder Pain Syndrome Committee of the International Consultation on Incontinence. Neurourol Urodyn 2010; 29(1): 191-198.
- 30. van de Merwe JP, Nordling J, Bouchelouche P, et al. Diagnostic criteria, classification, and nomenclature for painful bladder syndrome/interstitial cystitis: an ESSIC proposal. Eur Urol 2008 Jan; 53(1): 60-7.
- Wesselmann U, Baranowski AP, Börjesson M, et al. Emerging therapies and novel approaches to visceral pain. Drug Discov Today Ther Strateg. 2009 Fall; 6(3): 89-95.
- Giamberardino MA, Costantini R, Affaitati G, et al. Viscerovisceral hyperalgesia: characterization in different clinical models. Pain. 2010 Nov; 151(2): 307-22.
- Cervero F, Laird JM. Understanding the signaling and transmission of visceral nociceptive events. J Neurobiol. 2004 Oct; 61(1): 45-54.
- Nazif O, Teichman JM, Gebhart GF, et al. Neural upregulation in interstitial cystitis. Urology. 2007 Apr;69(4 Suppl):24-33.
- Merskey H, Bogduk N. Classification of Chronic Pain. Seattle, IASP press.
- 36. Oyama IA, Rejba A, Lukban JC, et al. Modified Thiele massage as therapeutic intervention for female patients with interstitial cystitis and high-tone pelvic floor dysfunction. Urology. 2004; 64: 862-865.
- Karin E. Westesson & Daniel A. Shoskes Chronic Prostatitis/Chronic Pelvic Pain Syndrome and Pelvic Floor Spasm: Can We Diagnose and Treat? Curr Urol Rep 2010; 11: 261-264.
- Rhonda Kotarinos Myofascial Pelvic Pain Curr Pain Headache Rep (2012) 16: 433-438 DOI 10.1007/s11916-012-0277-8.

- Weiss JM. Pelvic floor myofascial trigger points: manual therapy for interstitial cystitis and the urgency-frequency syndrome. J Urol. 2001; 166: 2226-2231.
- Anderson RU, Wise D, Sawyer T, Chan C.Integration of myofascial trigger point release and paradoxical relaxation training treatment of chronic pelvic pain in men. J Urol 2005; 174: 155-60.
- Simons DG. Review of enigmatic MTrPs as a common cause of enigmatic musculoskeletal pain and dysfunction. J Electromyogr Kinesiol 2004; 14: 95-107.
- Sandri S, Sommariva M. SIU Guidelines on Chronic Pelvic Pain 2011.
- 43. Zeng Xiao-yong, Liang Chen and Ye Zhang-qun Extracorporeal shock wave treatment for non-inflammatory chronic pelvic pain syndrome: a prospective, randomized and shamcontrolled study. Chin Med J 2012; 125(1): 114-118.
- 44. Montenegro ML1, Gomide LB, Mateus-Vasconcelos EL, Rosa-e-Silva JC, Candido-dos-Reis FJ, Nogueira AA, Poli-Neto OB. Abdominal myofascial pain syndrome must be considered in the differential diagnosis of chronic pelvic pain.Eur J Obstet Gynecol Reprod Biol. 2009 Nov;147(1):21-4. doi: 10.1016/j.ejogrb.2009.06.025. Epub 2009 Jul 22.
- 45. Stacy J1, Frawley H, Powell G, Goucke R, Pavy T. Persistent pelvic pain: rising to the challenge. Aust N Z J Obstet Gynaecol. 2012 Dec;52(6):502-7. doi: 10.1111/j.1479-828X. 2012.01473.x. Epub 2012 Sep 23.
- 46. Fall M1, Baranowski AP, Elneil S, Engeler D, Hughes J, Messelink EJ, Oberpenning F, de C Williams AC; European Association of Urology. EAU guidelines on chronic pelvic pain. Eur Urol. 2010 Jan; 57(1): 35-48. doi: 10.1016/j.eururo.2009.08.020. Epub 2009 Aug 31.
- 47. Zimmermann R1, Cumpanas A, Hoeltl L, Janetschek G, Stenzl A, Miclea F Extracorporeal shock-wave therapy for treating chronic pelvic pain syndrome: a feasibility study and the first clinical results. BJU Int. 2008 Sep; 102(8): 976-80. doi: 10.1111/j.1464-410X.2008.07742.x. Epub 2008 May 28.
- 48. Zimmermann R1, Cumpanas A, Miclea F, Janetschek G. Extracorporeal shock wave therapy for the treatment of chronic pelvic pain syndrome in males: a randomised, double-blind, placebo-controlled study. Eur Urol. 2009 Sep; 56(3): 418-24. doi: 10.1016/j.eururo.2009.03.043. Epub 2009 Mar 25.
- Marszalek M, Berger I, Madersbacher S. Low-energy extracorporeal shock wave therapy for chronic pelvic pain syndrome: finally, the magic bullet? Eur Urol. 2009 Sep; 56(3): 425-6. doi: 10.1016/j.eururo.2009.03.075. Epub 2009 Apr 3.
- 50. Vahdatpour B1, Alizadeh F, Moayednia A, Emadi M, Khorami MH, Haghdani S. Efficacy of extracorporeal shock wave therapy for the treatment of chronic pelvic pain syndrome: a randomized, controlled trial ISRN Urol. 2013 Aug 28; 2013: 972601. doi: 10.1155/2013/972601. eCollection 2013.
- Rompe JD, Kullmer K, Vogel J et al. Extracorporeal shockwave therapy. Experimental basis, clinical application. Orthopade 1997; 26: 215-28.
- 52. Melzack R, Wall PD. Pain mechanisms: a new theory. Science 1965; 150: 971-9.
- WangCJ, Wang FS, Yang KD et al. Shock wave therapy induces neovascularization at the tendon-bone junction. A study in rabbits. J Orthop Res 2003; 21: 984-9.
- Manganotti P, Amelio E. Long term effect of shock wave therapy on upper limb hypertonia in patients affected by stroke. Stroke 2005; 36: 1967-71.
- Wess OJ. A neural model for chronic pain and pain relief by extracorporeal shock wave treatment. Urol Res 2008; 36: 327-34.
- 56. Tung CW, Cheon WC, Tong A. Novel treatment of chronic perineal pain in a woman by extracorporeal shock wave therapy: A case report and published work review. J Obstet Gynaecol Res. 2014 Aug 28. doi: 10.1111/jog.12487.

Correspondence to:

E-mail: dott.andreameneghini@gmail.com

Andrea Meneghini, M.D.

Re Native surgery and pelvic floor surgery

I write to comment on Andri Nieuwoudt's excellent editorial on vaginal surgery (Native Surgery and Pelvic Floor Surgery, Pelviperineology 2014: 33;99). I fully support his view that we need to look at the demands of pelvic surgery in a proper balanced way. In particular, to pay attention to correct planes, blood loss, and the anatomy of what we are seeking to repair. I begin with an anatomical perspective on the damaged tissues we all seek to repair.

Expressing a fully flexed large head of 9.4 to 9.5 cm through a normal pelvic inlet and outlet, the bony diameter being only 12-13 cm, is liable to stretch or tear the vagina and its supporting ligaments.

Even worse as regards tissue damage is a deflexed head which is 11.2 cm in diameter. There is not much room for the pelvic organs as the baby descends down the canal. It is inevitable that damage will occur in many patients, especially in this era of what we used to call "elderly primiparas", which now seems to be the norm. Certainly depolymerisation of the collagen occurs so collagen loses 95% of it strength.¹ At best, the tissues remain stretched and at worst, torn post-delivery. In his classic work, Yamada² examined the strength of the connective tissues of the body. He stated that ligaments had an estimated breaking strain approximately 300 mg/mm2, while the vagina had a much weaker breaking strength, 60 mg/mm2.

The pelvic ligaments suspend the organs from the bony pelvis. Organ support is not the function of the vagina. That is the role of ligaments. These act as joists to support the vaginal membrane which acts like a plaster board.

The vagina is essentially an elastic membrane with little inherent strength. Its role is to help the ligaments to support the organs and to transmit the muscle forces for urethral opening and closure. This stretching counteracts the hydrostatic pressure at the bladder base and so prevents displacement of the stretch receptors which initiate the micturition reflex. As the vagina is an organ, it cannot regenerate once it is excised. Surgical excision, stretching and tightening the vagina only serve to further weaken it further, potentially losing the elasticity required for symptom control.

The differential strengths, 300 mg/mm2 for the ligaments and 60 mg/mm2 for the vagina mandate a different approach for repair of each of these structures.

1. Vaginal elasticity should be preserved at all times (no excision). Any mesh applied to the vagina, even biological mesh will only stiffen it with potential loss of elasticity.

2. If the supporting ligament is excessively weak, it cannot be repaired, and needs to be reinforced by a tape. This stimulates the deposition of collagen which forms an artificial neoligament which work much like ceiling joists hold up the plasterboard (vaginal epithelium).

3. Surgery should be minimal. Large dissections should be avoided, as they have the potential to bleed and to cause organ damage.

There are only 5 ligamentous structures which support the vagina and uterus: pubourethral, ATFP, cardinal, uterosacral and perineal body.

We have found that reinforcing these 5 structures with thin strips of tape is sufficient to cure all pelvic organ prolapses, even of major degree. The same operations have been shown to achieve a high cure rate for bladder, bowel and chronic pelvic pain symptoms, even with minor degrees of prolapse.

REFERENCES

- Rechberger T, Uldbjerg N & Oxlund H. Connective tissue changes in the cervix during normal pregnancy and pregnancy complicated by a cervical incompetence *Obstets & Gynecol*. 1988; 71:563-567.
- Yamada H. Aging rate for the strength of human organs and tissues. *Strength of Biological Materials*, Williams & Wilkins Co, Balt. (Ed) Evans FG. 1970; 272-280.

PETER PETROS

St. Vincent's Hospital Clinical School, Academic Department of Surgery, University of NSW, Sydney E-mail: pp@kvinno.com

Correspondence on the cardinal ligament

Dear Editor,

In the clinical study by F. Wagenlehner, P. Petros, A. Gunnemann, P.A. Richardson, Y. Sekiguchi (Cardinal ligament: a live anatomical study, Pelviperineolofy 2013; 32: 72-75), the Authors defined the cardinal ligaments insert not only on the lateral part of the cervix but also in its anterior part. From the anatomical point of view, the function of sustain of the pelvic viscera is ascribed to the retroperitoneal connective tissue and is based on the description of connective condensations forming visceral fascias (rectal, cervicovaginal and vesical fascia, respectively) and ligaments. According to some authors the socalled visceral pelvic fascia (endopelvic fascia) would include a fibrous connective system that forms 2 paired ligaments:1-3 the sacropubic laminae and the cardinal ligaments of Mackenrodt. In particular, the cardinal ligaments of Mackenrodt run transverse from the pelvic wall to the uterine cervix.

Others have studied the histological structure of the retroperitoneal connective tissue in various regions of the female pelvis, including the base of the broad ligament, sacrouterine ligaments and so forth, and showed the absence of true ligamentous structures (although not all abandoned the theory of the existence of well defined structures with supporting function).⁴⁻⁸ There is no doubt that these disagreements depend on the tendency to mix observations made in the cadaver with those in the living subject, as well as those found in normal with those derived from pathologically altered structures. In addition, postmortem tissue alterations, artifacts of preparation and absence of muscular tone may deeply modify the true anatomical organization of the retroperitoneal connective tissue. De Caro et al.⁸⁻⁹ reported that in the female pelvis ligaments or bundles do not exist as morphologically defined fibrous structures but only as areolar connective tissue. In particular, the cardinal ligaments correspond respectively to the uterine vessels, around which there is areolar adipose tissue with smooth muscle cells. In particular, after removing the lipid component from the adipose lobules, the retroperitoneal connective tissue consists of thin connective laminae forming a 3-dimensional mesh linked to the connective sheaths of the neurovascular bundles and parietal pelvic fascia.⁸ The 3-D mesh, that constitutes the retroperitoneal connective tissue at rest, assumes the appearance of a strong cable when it is placed under tension (for instance, traction on the cervix or paracervical tissues), which may explain the apparent ligaments visible during surgery. In this perspective, the spatial organization of the retroperitoneal connective tissue constitutes an anatomical device, which, passing the functional limits of any individual ligament, has elastic supporting properties. These properties may be compromised by modifications of the connective tissue (during menopause), which might explain the cause of pelvic viscera prolapse due to reduction of supporting properties.¹⁰⁻¹¹

REFERENCES

- 1. Bastide G, Soutoul JH. Le tissu cellulaire et le peritoine pelvien chez la femme. XXVI Assises Francaises de Gynecologie, Masson, Paris (1973).
- 2. Testart J. Le tissu cellulo-fibreux sous-peritoneal du pelvis feminin. Etude anatomique. Arch Anat Path 1967; 15 : 159-162.
- Staskin DR, Hadley HR, Leach GE, Scmidbauer CP, Zimmern P, Raz S. Anatomy for vaginal surgery. Sem Urol 1986; 4:2-10.
- 4. Blaisdell FE. The anatomy of the sacrouterine ligaments. Anat Rec 1917; 12: 1-15.
- Berglas B, Rubin IC. Histologic study of the pelvic connective tissue. Surg Gynec Obst 1953; 97: 277-287.
- 6. Campbell RM. The anatomy and histology of the sacro-uterine ligaments. Amer J Obst Gynec 1950; 59: 1-15.
- 7. Bastian D, Lassau JP. The suspensory mechanism of the uterus. Anat Clin 1982; 4:147-149.
- De Caro R, Aragona F, Herms A, Guidolin D, Brizzi E, Pagano F. Morphometric analysis of the fibroadipose tissue of the female pelvis. J Urol. 1998; 160:707-13.
- Macchi V, Munari PF, Brizzi E, Parenti A, De Caro R. Workshop in clinical anatomy for residents in gynecology and obstetrics. Clin Anat. 2003; 16:440-7.
- Ulmsten U, Ekman G, Giertz G, Malmstrom A. Different biochemical composition of connective tissue in continent and stress incontinent women. Acta Obst Gynec Scand 1987; 66: 445-460.

 Falconer C, Ekman G, Malmstrom A, Ulmsten U. Decreased collagen synthesis in stress-incontinent women. Obst Gynec 1994; 84: 583-588.

RAFFAELE DE CARO

Institute of Human Anatomy, Department of Molecular Medicine, University of Padova, Italy rdecaro@unipd.it

Dear Editor,

The clinical study by F. Wagenlehner et Al (Cardinal ligament: a live anatomical study, Pelviperineolofy 2013; 32:72-75), is definitely a very interesting one, looking with a fresh and significantly different eye on the important issue of the cardinal ligament. The cardinal ligament is obviously a substantial component of the pelvic floor supportive architecture, together with the sacro-cervical and the cervico-pubic ones. Understanding of the accurate anatomical, and - even more- the functional properties of the cardinal ligaments is therefore of much value. Until lately was our knowledge based on rather "ancient" anatomical descriptions, derived from cadaveric studies. This is biased by the tissue post mortem and fixation changes, that avoids the possibility to evaluate properly the influence of the cardinal ligaments on neighboring viscera, as the bladder. Evaluating the cardinal ligaments anatomy and function on living patients, is a new and probably better way to explore this field, and comparing patients with broken and healthy ligaments is definitely advocated. Understanding that the cardinal ligaments are inserted not only to the uterine cervix but also to the bladder sheds new light on our perception of the centro-apical compartment of the pelvic floor and on the ways we might elect to take for adequate surgical reconstruction.

MENAHEM NEUMAN

Urogynecology, Ob-Gyn, Western Galilee Hospital, Nahariya, Israel mneuman@netvision.net.il

ERRATA CORRIGE

Pelviperineology 2015; 34 (1):11

Klaus Goeschen. Role of uterosacral ligaments in the causation and cure of chronic pelvic pain syndrome. The picture 19a has its legend in Fig 19c and picture 19c is described in Fig 19a. The text in the journal online is correct.





International Pelviperineology Congress

September 5-7, 2015 Harbiye Military Museum, İstanbul - Turkey

www.pelviperineology2015.org

ORGANIZATION SECRETARIAT Serenas International Tourism

SERENAS E.

fukaridudullu ÜMRANİYE /TURKEY Phone: +90 216 594 58 26 Fax :+90 216 594 57 99 Famail: senem.okcu@serenas.com.tr JRL : www.serenas.com.tr

Joint meeting with ISPP & US, Turkey

DILAGENT®

Curative "exercises" for anal fissures, haemorrhoids, hypertonic muscles and postsurgical stenosis

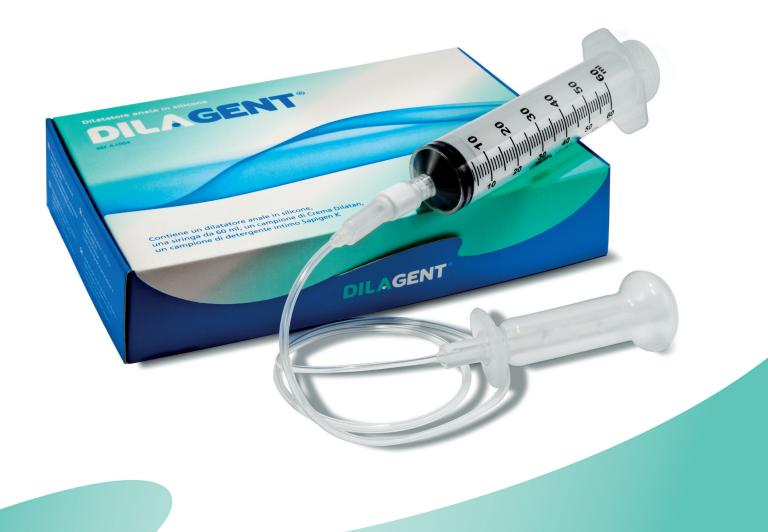

DILAGENT is a **soft silicone** anal dilator. It is indicated for the treatment of anorectal diseases caused by a hypertonic sphincter, namely anal fissures, haemorrhoids and painful spasms after surgical treatment of the anorectal segment. It is also effectively used in cases of postsurgical stenosis of the anal canal.

